

Recognition of Adverse Reactions following Smallpox Vaccination

**Department of Health and Human Services
Centers for Disease Control and Prevention
January 22, 2003**

Recognition of Adverse Reactions following Smallpox Vaccination

- **Learning Objectives:**
 - **Describe the common and serious adverse reactions expected after smallpox vaccination**
 - **Describe the treatment options available to treat a person with an adverse reaction following smallpox vaccination**

Adverse Event vs. Adverse Reaction

- **Adverse reaction:** untoward effect extraneous to the vaccine's primary purpose of producing immunity
 - shown to be caused by the immunization
 - aka vaccine side effects or complications
- **Adverse event:** untoward effects observed or reported following immunizations, but a causal relationship between the two have yet to be established.

Expected Reactions following vaccination

- Fatigue, headache, myalgia, regional lymphadenopathy, and lymphangitis
- Pruritus, swelling, and erythema at vaccination site
- Satellite lesions are benign findings and require no therapy
- Fever

Fever in Children

- **Historically first-time vaccination in children:**
 - **>100F for >1 day on day 4-14 following vaccination (70%)**
 - **>102F (15-20%)**

Fever in Adults

- **Less common in adults than children**
- **When fever occurs in adults it is more frequently noted in first-time vaccinees than revaccinees**

Smallpox Vaccine Reactions: NIH Dilutional Trial Experience in First-time vaccinees* (n=680)

Symptoms occurring within two weeks post-vaccination

- Fatigue (50%), headache (40%), muscle aches and chills (20%), nausea (20%)
- Fever \geq 100F (10%)
- Pain at site (86%)
- Regional lymphadenopathy (54%)
- Sufficiently ill (30%)
 - Trouble sleeping
 - Missed school, work or recreational activities

*Frey et al NEJM 2002 346(17):1265-74



CDC Diary Card Database unpublished, 2002

- **Similar findings regarding type and frequency of symptoms (n~600)**
- **Majority reported symptoms (not including pruritus) on post-vaccination days 3-7 (78%)**
- **Both NIH and CDC: majority of symptoms were self limited and required only symptomatic care**

Smallpox Vaccine Adverse Reactions

- Nonspecific dermatological conditions
- Inadvertent inoculation
- Ocular vaccinia
- Generalized vaccinia
- Eczema vaccinatum
- Progressive vaccinia (vaccinia necrosum)
- Post-vaccinial encephalitis
- Fetal vaccinia
- Other
- Not yet characterized

Major Complications of Smallpox Vaccination

- Definitive studies of complications of smallpox vaccination by Lane et al, published in 1969-1970
- Led to the recommendation to cease routine smallpox vaccination in the United States

Smallpox vaccine Adverse Reaction Rates*

Reaction	Primary Vaccination
Inadvertent inoculation	25-529
Generalized vaccinia	23-242
Eczema vaccinatum	10-39
Progressive vaccinia	0.9-1.5
Post-vaccinial encephalitis	3-12
Death	1

***Rates per million primary vaccinations.**

Source: Lane 1968 National and State Surveys



Adverse Reactions in Contacts

- Close contact, relaxed infection control usually occurring in the home
- Nosocomial infection(s) reported
- Same risk factors
- Reports of Inadvertent inoculation, eczema vaccinatum and fetal vaccinia
- Contacts with eczema or atopic dermatitis have more severe EV and worse outcome

Smallpox vaccine Adverse Deaths (1959-1966 and 1968)*

Adverse Reaction(s)	Deaths (%)
Central Nervous System disease	36 (52%)
Progressive vaccinia	19 (28%)
Eczema vaccinatum	12 (18%)
	Total N=68 deaths

***Source: Lane et al. Deaths attributable to smallpox vaccination. JAMA 1970;212**



Smallpox Vaccine Adverse Reactions

- Adverse reaction rates may be higher today than in 1960s
- More persons at risk because of higher prevalence of immunosuppression and eczema/atopic dermatitis
- Adverse reaction rates lower among previously vaccinated persons
- Limit occurrence of adverse reactions with appropriate screening

Laboratory Diagnostics

- Adverse reactions most often diagnosed by clinical evaluation and history
- Diagnostic testing usually done to rule out other conditions (e.g., varicella, herpes simplex)
- Serologic testing for vaccinia usually not helpful in majority of cases without baseline values

Treatment of Adverse Reactions

- Under Investigational New Drug Protocol(s):
 - Vaccinia immune globulin (VIG)
 - Cidofovir (second line)
- Available from CDC and DoD
- For use in select adverse events

Vaccinia Immune Globulin (VIG)

- Immunoglobulin fraction of plasma from persons vaccinated with vaccinia vaccine
- Effective for treatment of eczema vaccinatum, progressive vaccinia, generalized vaccinia (severe form), and select cases of ocular vaccinia
- Not effective in post-vaccinial encephalitis

Cidofovir

- **Antiviral**
- **Activity against Orthopoxviruses in vitro and animal models**
- **Currently approved for treatment of CMV retinitis in persons with AIDS**

Nonspecific Rashes

- Flat, erythematous, macules or patches, and generalized urticarial rashes
- Usually do not become vesicular
- Onset ~ 10 days post-vaccination
- Afebrile patient, well appearing
- Spontaneously resolves ~2-4 days
- Immune response vs. viral replication
- Antipruritics



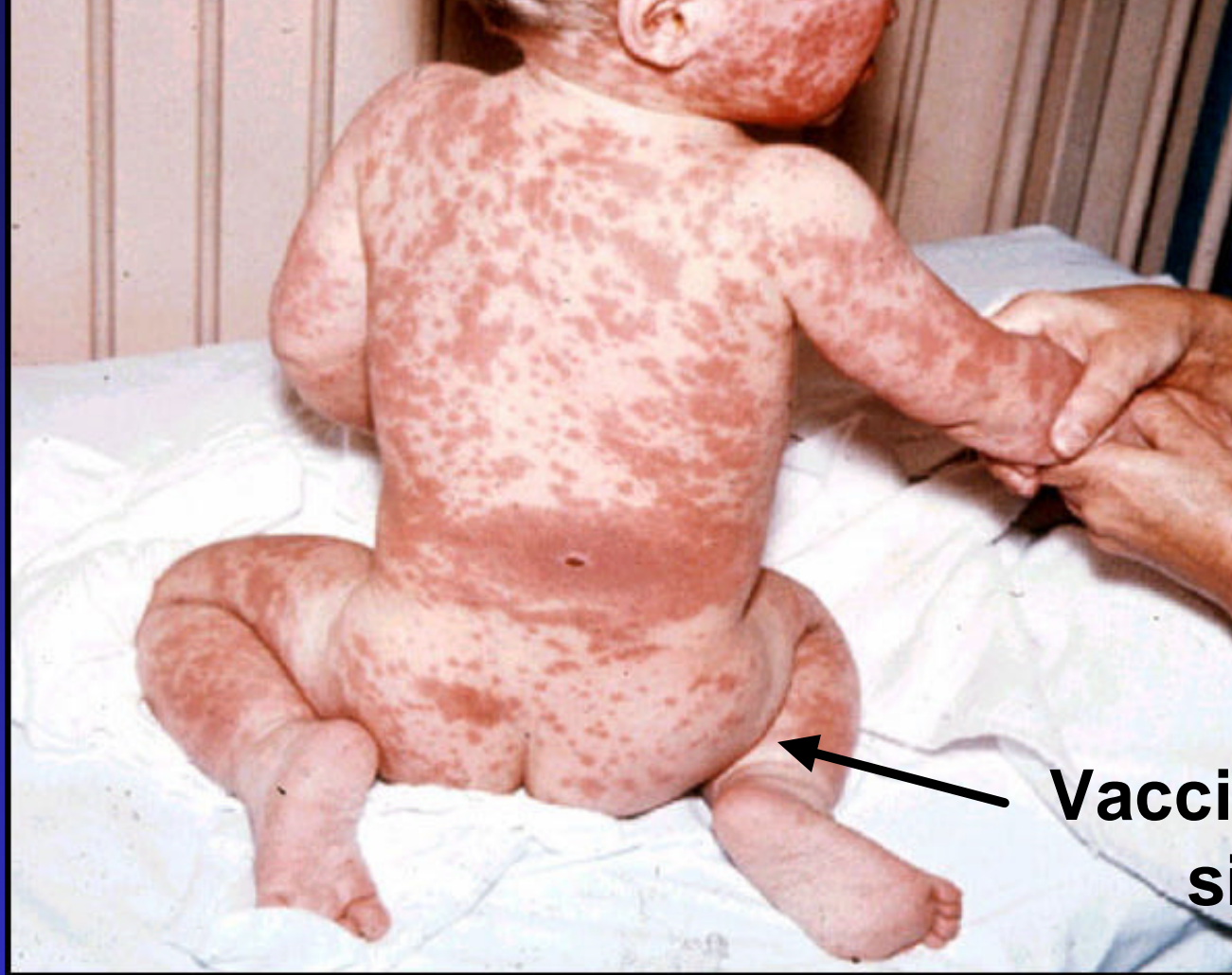

**Vaccination
site**

Nonspecific rash following smallpox vaccination

Photo credit: J. Michael Lane, MD MPH

CDC Teaching slide set

Adverse reactions following smallpox vaccination





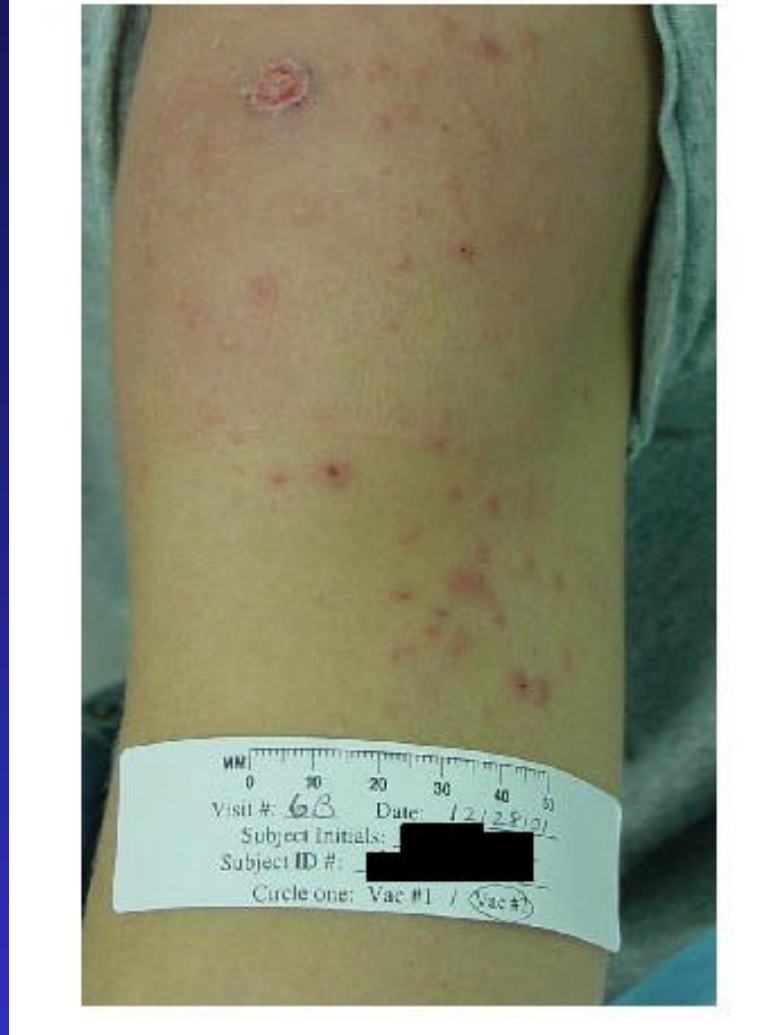

Nonspecific rash following smallpox vaccination

Photo credit: Vaccination reactions in vaccinia-naïve volunteers in a clinical study of diluted Drvyax® enrolled in NIAID VTEUs





Erythema Multiforme

- Variety of lesions include macules, papules, urticaria, and typical bulls-eye (targetoid) lesions
 - Central, dark papule, surrounded by pale zone and a halo of erythema
- Course is extrapolated from other infectious agents (HSV, mycoplasma)
- ~10 days after vaccination
- Occasional Stevens-Johnson syndrome
 - >2 mucosal surfaces / 10% BSA



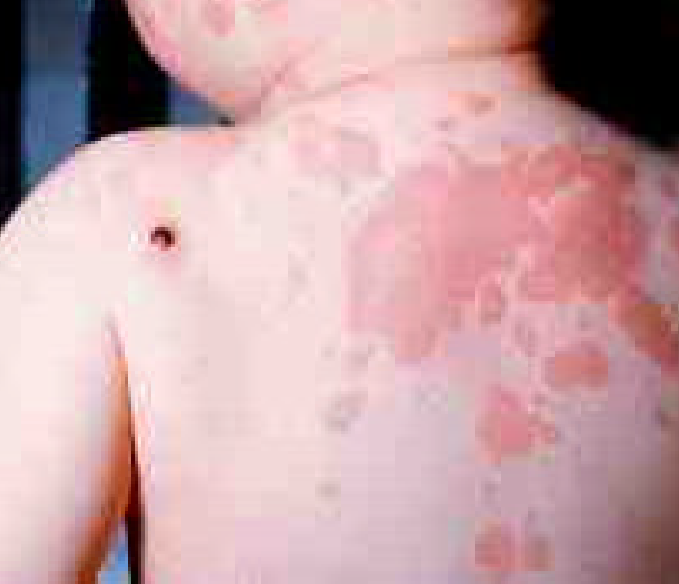

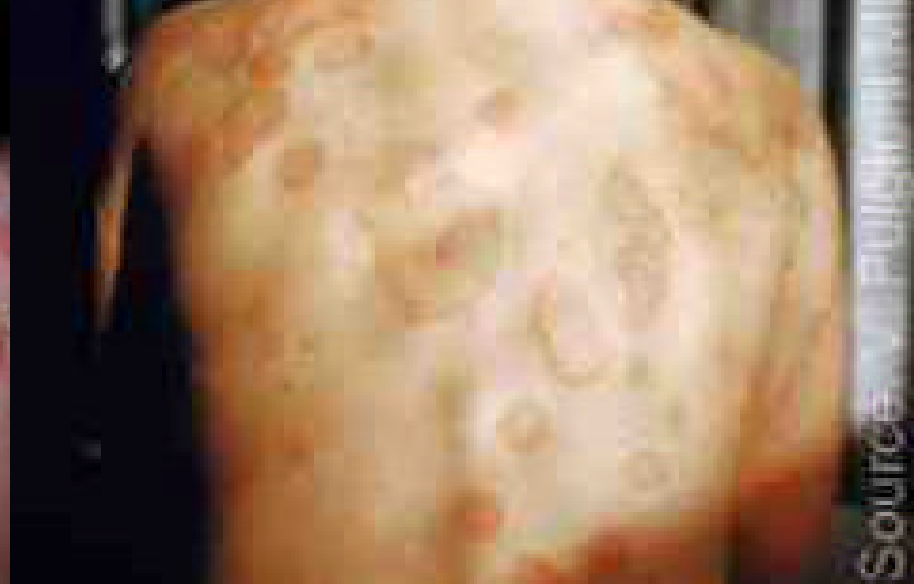

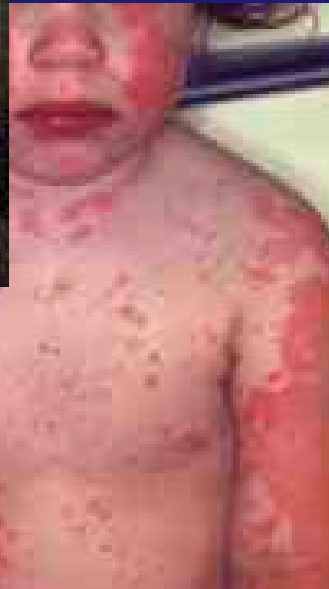

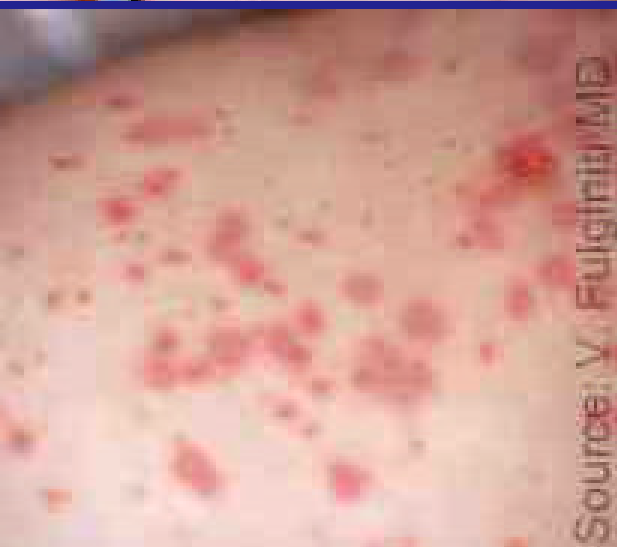

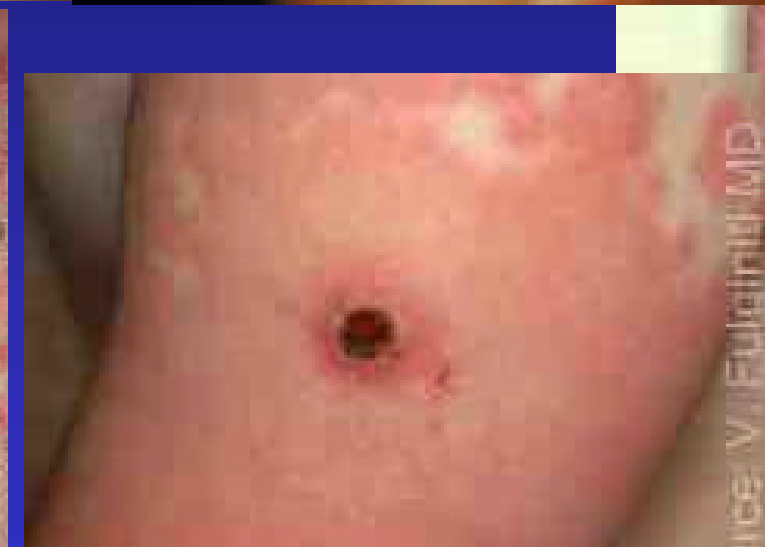

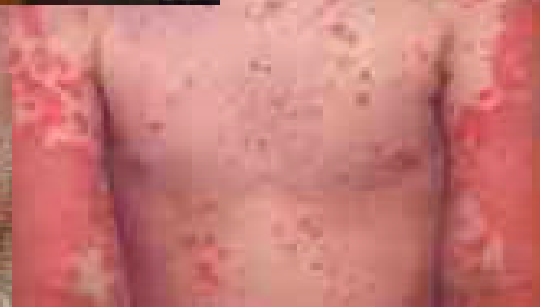

ERYTHEMA MULTIFORME

Photo credit: V. Fulginiti, MD and Logical Images

<http://www.bt.cdc.gov/training/smallpoxvaccine/reactions/default.htm>



EM and SJS

- Hypersensitivity reactions
- Lesions are not thought to contain virus
- Antipruritics
- VIG not indicated
- Supportive care (hospitalize for SJS)
- Role of steroids in SJS controversial
 - Consult immunologist, dermatologist, or infectious disease specialist

Stevens-Johnson Syndrome

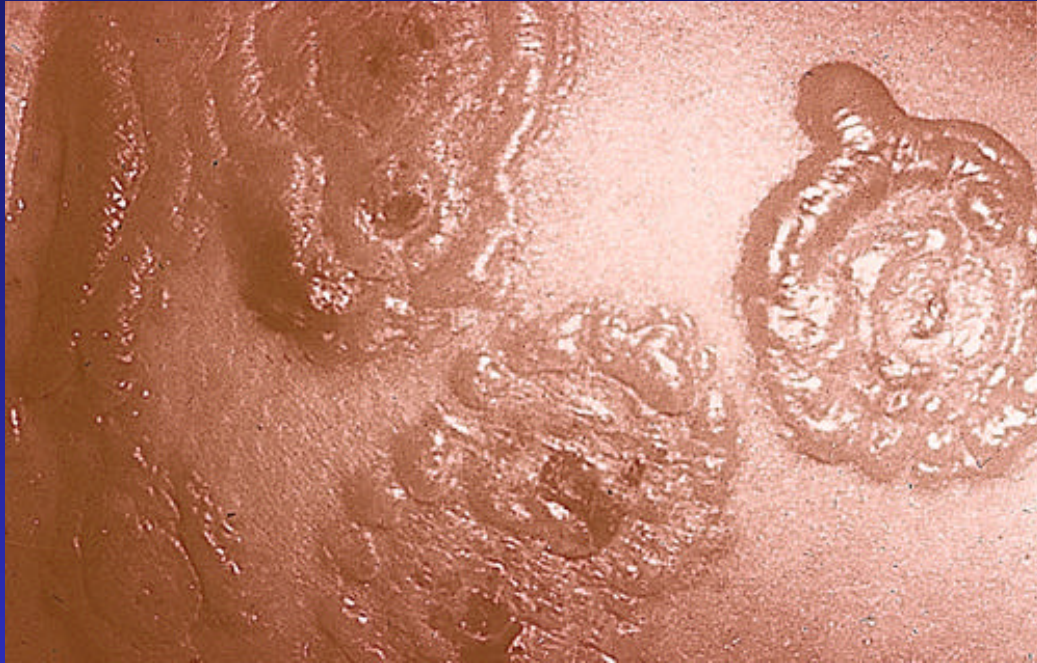

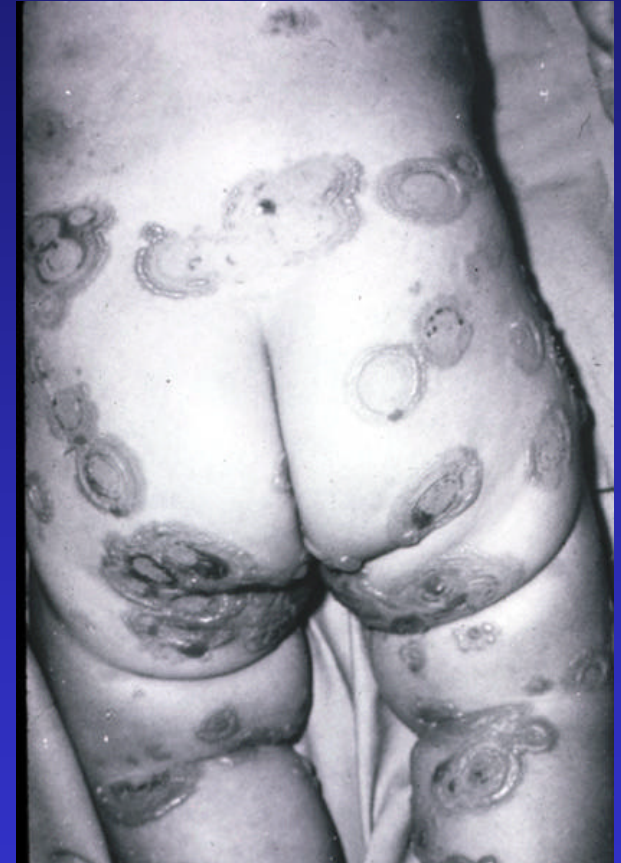

Photo credit: J. Michael Lane, MD MPH

CDC Teaching slide set

Adverse reactions following smallpox vaccination



Inadvertent Inoculation

- **Transfer of vaccinia virus from vaccination site to another site on the body, or to a close contact**
- **Most frequent complication of smallpox vaccination**
- **Most common sites are periocular/ocular, face, nose, mouth, genitalia, rectum**
- **Lesions contain vaccinia virus and follow vaccination course**



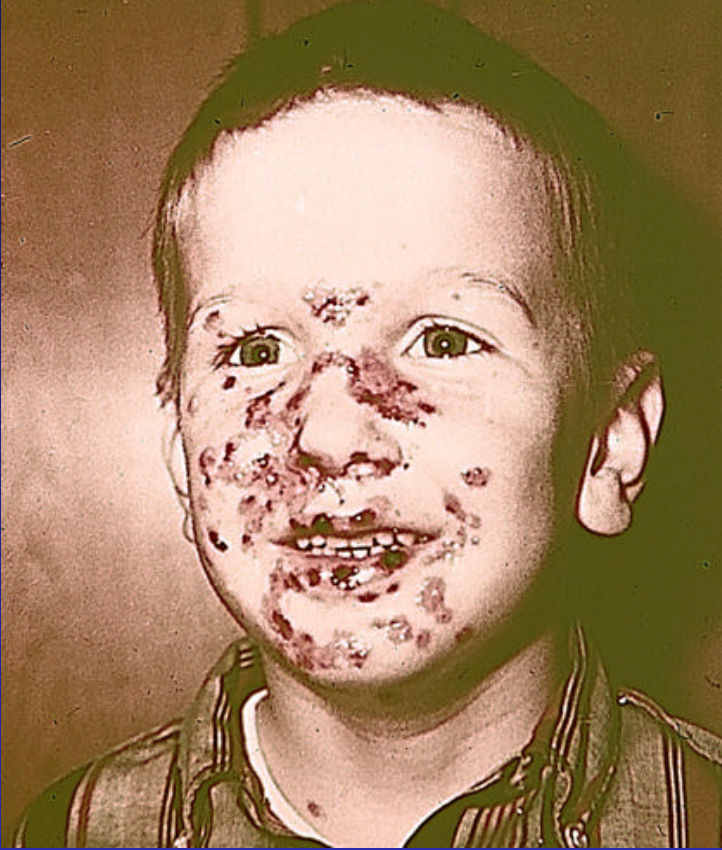

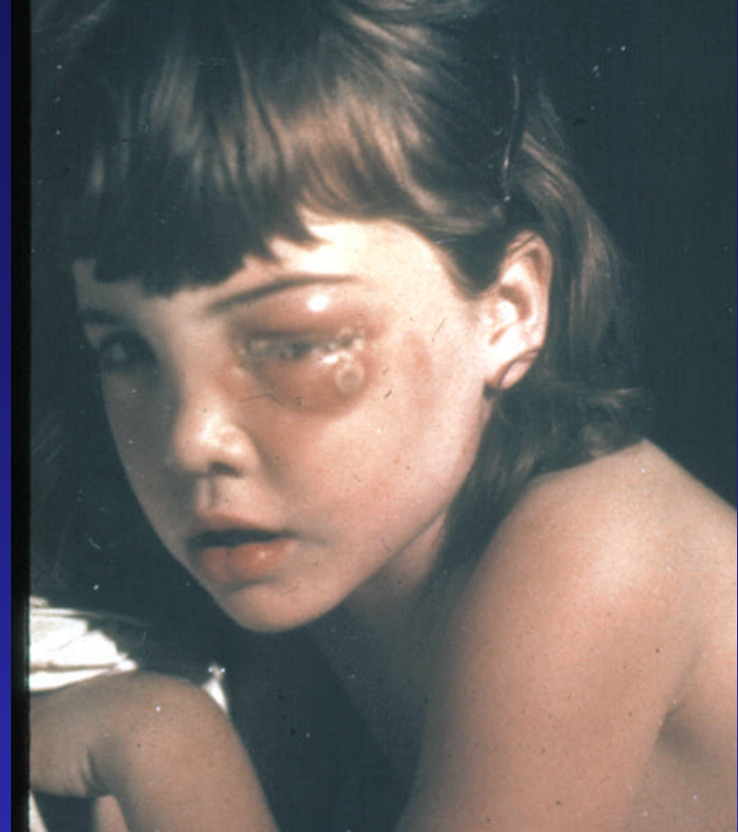

Inadvertent inoculation

Photo credit: J. Michael Lane, MD MPH

CDC Teaching slide set

Adverse reactions following smallpox vaccination





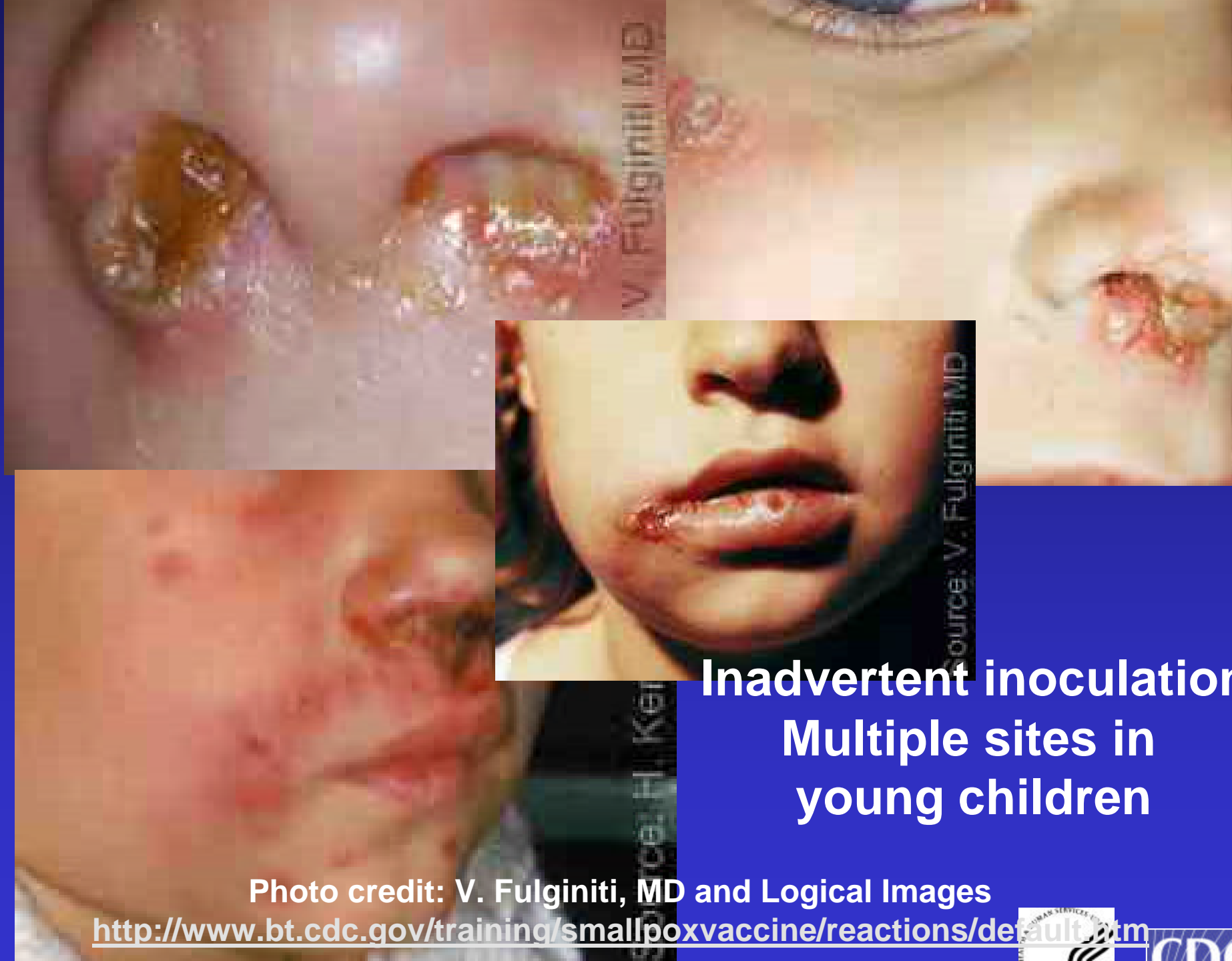

Inadvertent inoculation Multiple sites in young children

Photo credit: V. Fulginiti, MD and Logical Images

<http://www.bt.cdc.gov/training/smallpoxvaccine/reactions/default.htm>



Inadvertent Inoculation

- Hand washing after contact with vaccination site or contaminated material most effective prevention
- Uncomplicated lesions require no therapy, self-limited, resolve in ~3 weeks
 - Risk factors: disruption of epidermis or very young
- VIG may speed recovery if extensive or severe manifestation (e.g., significant pain)



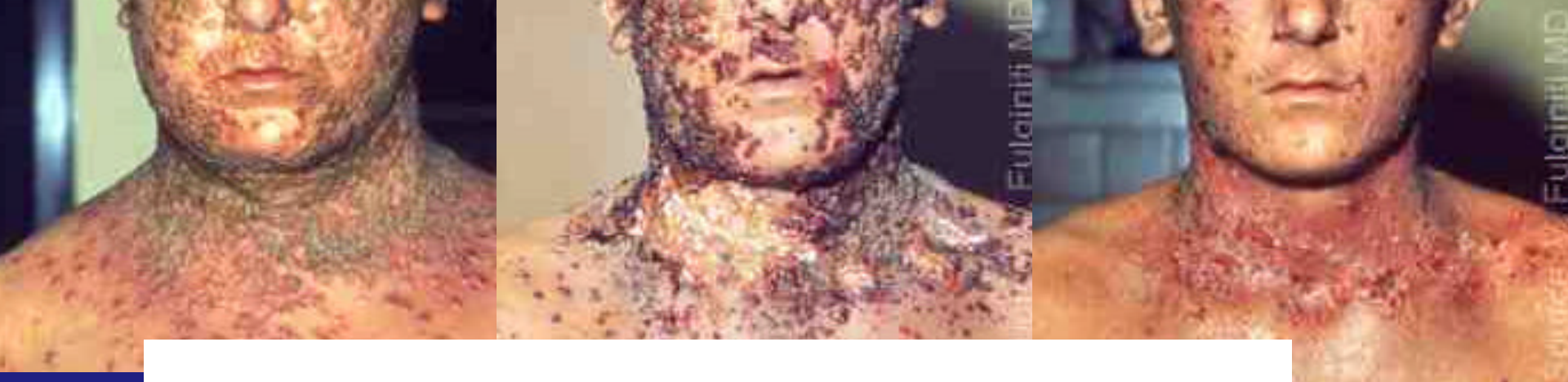

Vaccinia spreading to areas of acne



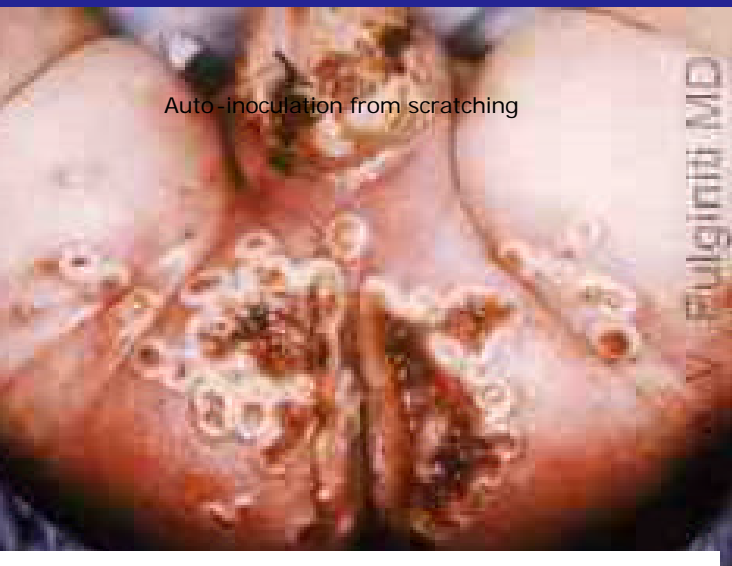

Diaper area



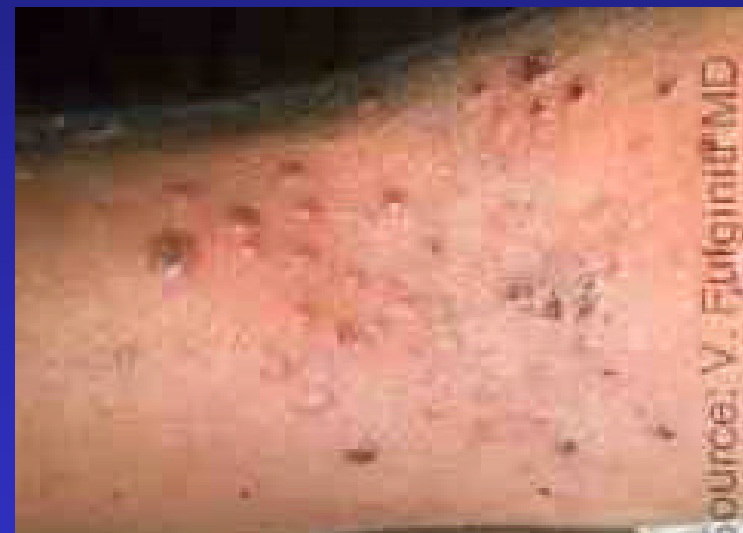

Implantation
from scratching

Photo credit: V. Fulginiti, MD and Logical Images

<http://www.bt.cdc.gov/training/smallpoxvaccine/reactions/default.htm>

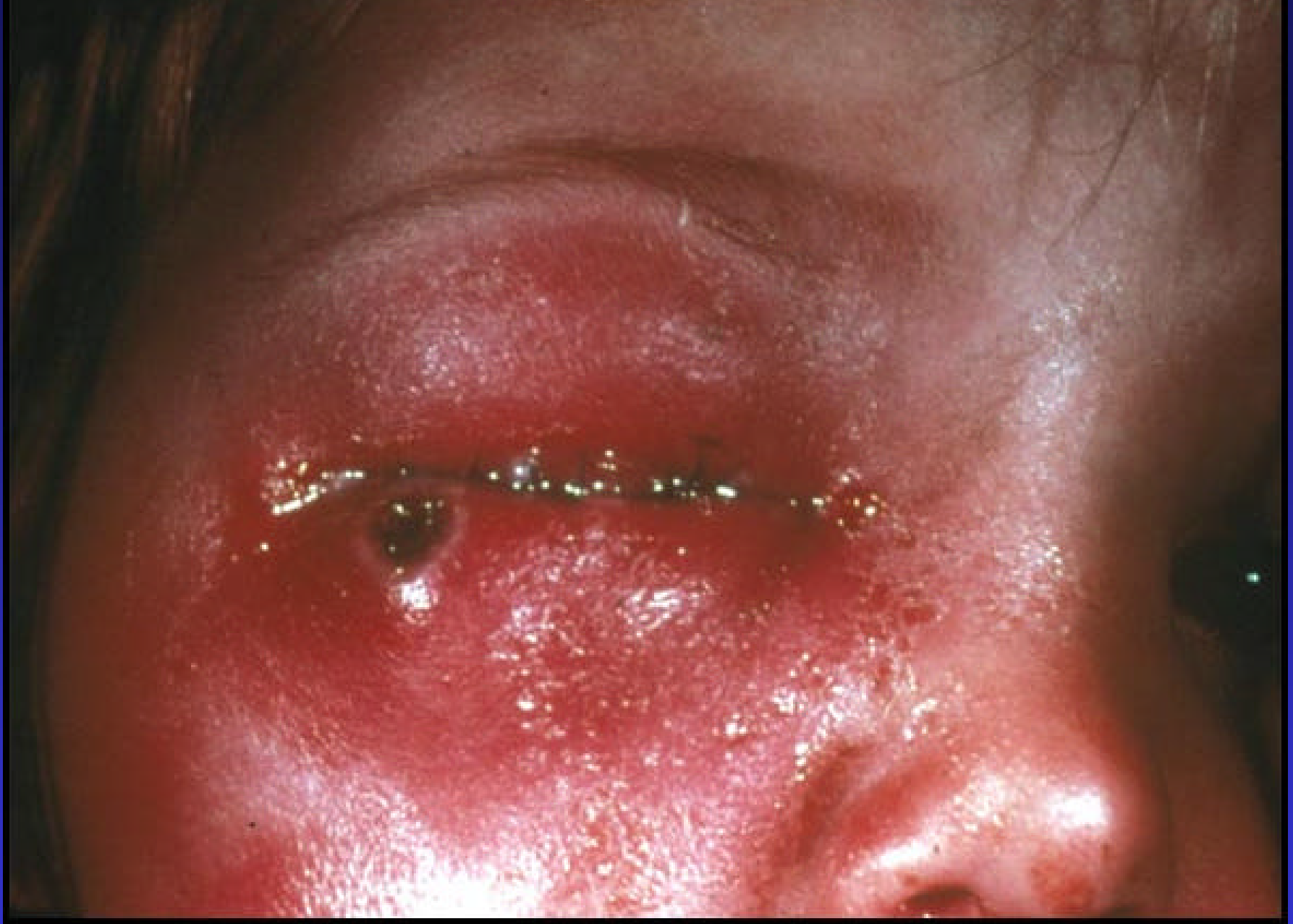

**Inadvertent inoculation resulting
in ocular vaccinia infection**

Ocular Vaccinia

- May present as blepharitis, conjunctivitis, keratitis, iritis, or combination
- Should be managed in consultation with an ophthalmologist
- Treatment may include topical ophthalmic antiviral agents, topical steroids and topical antibacterials and VIG



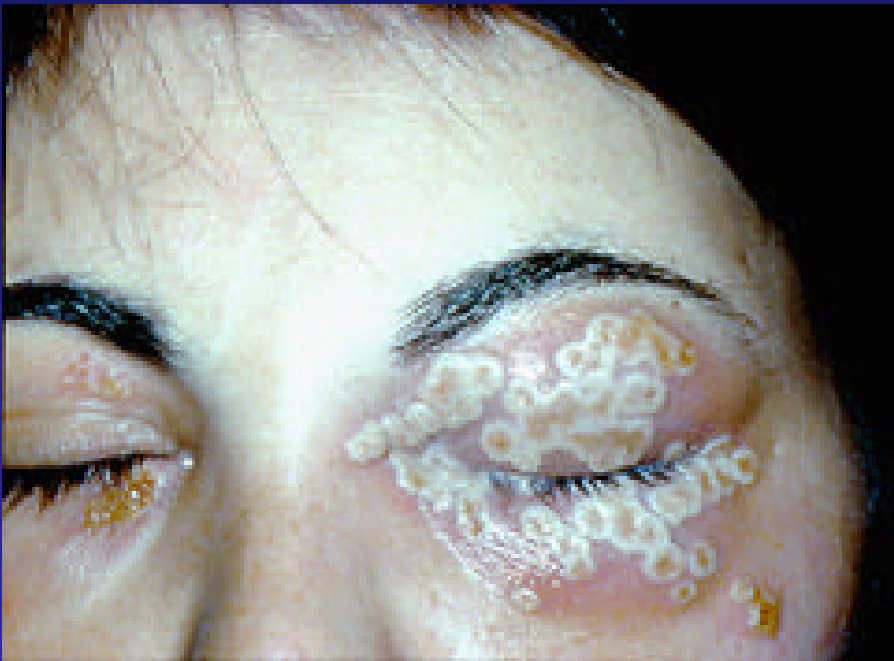

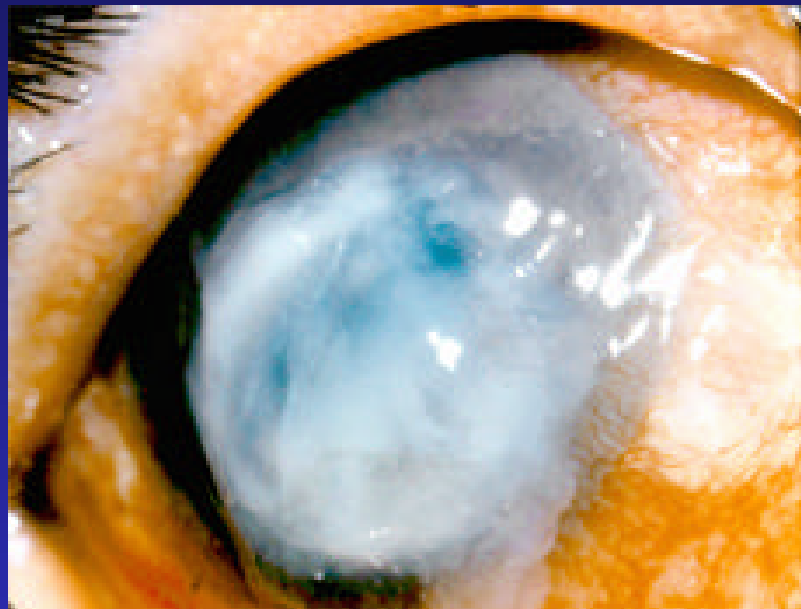

Ocular vaccinia

Photo credit: D. Pavan-Langston in AJO, unpublished 2003

Generalized Vaccinia

- Vesicles or pustules appearing on normal skin distant from the vaccination site
- Usually occur 6-9 days after vaccination
- Anywhere on body; Few or numerous lesions
- Regional form (extensive satellite vesiculation)
- Can be confused with EM when there is significant erythema
- Often accompanied by fever, headache, and myalgias



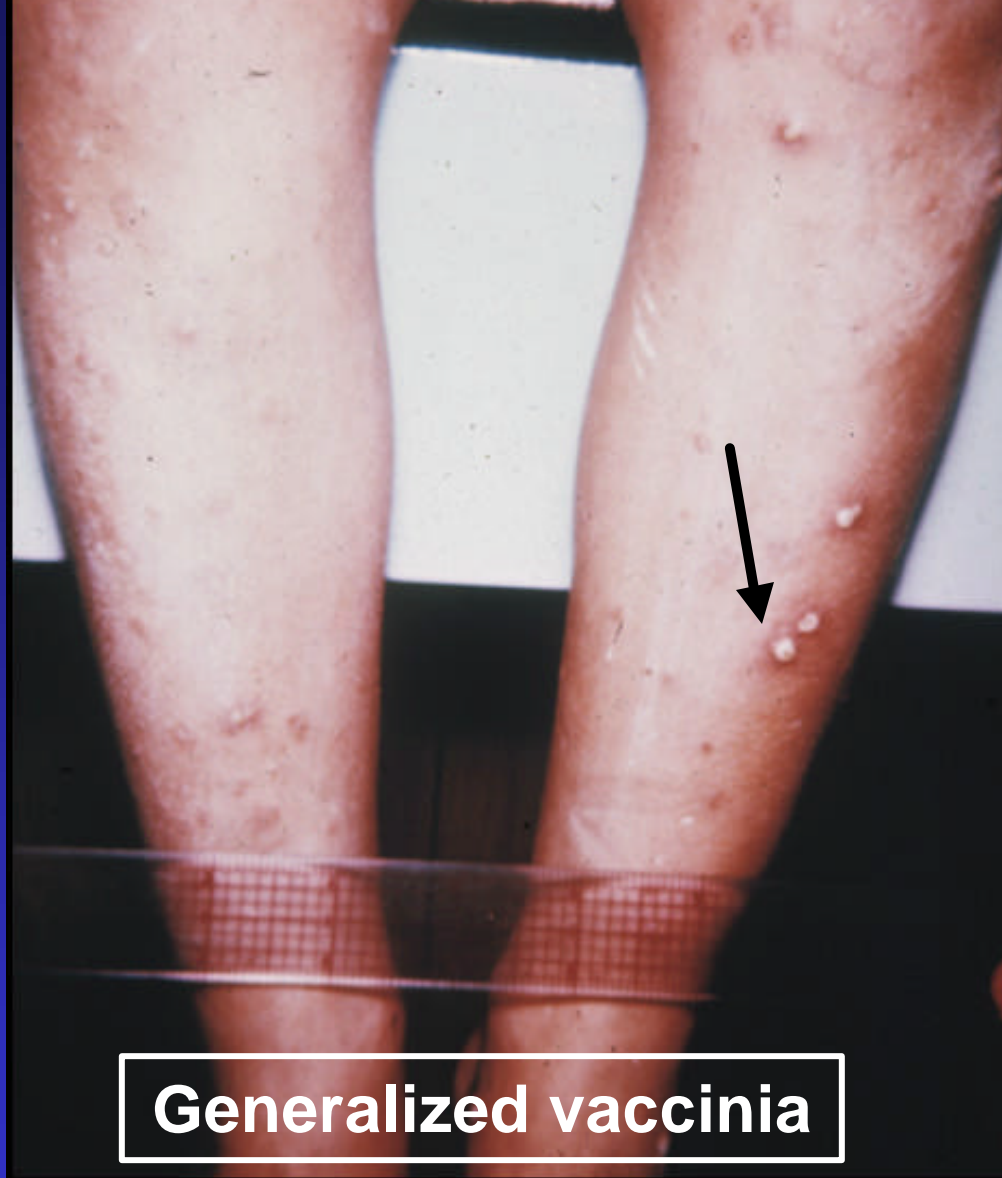

Photo credit: J. Michael Lane, MD MPH
CDC Teaching slide set
Adverse reactions following smallpox vaccination

Generalized Vaccinia

- Differential diagnosis
 - Erythema multiforme
 - Eczema vaccinatum
 - Inadvertent inoculation at multiple sites
 - Early progressive vaccinia
 - Disseminated herpes
 - Severe varicella

Generalized Vaccinia

- **Generally self-limited in immunocompetent hosts**
- **Most cases do not require therapy**
- **VIg may be considered for severe disease or underlying illness**
- **Thought to be due to viremia**
- **Lesions contain vaccinia use infection control precautions**

GENERALIZED VACCINIA



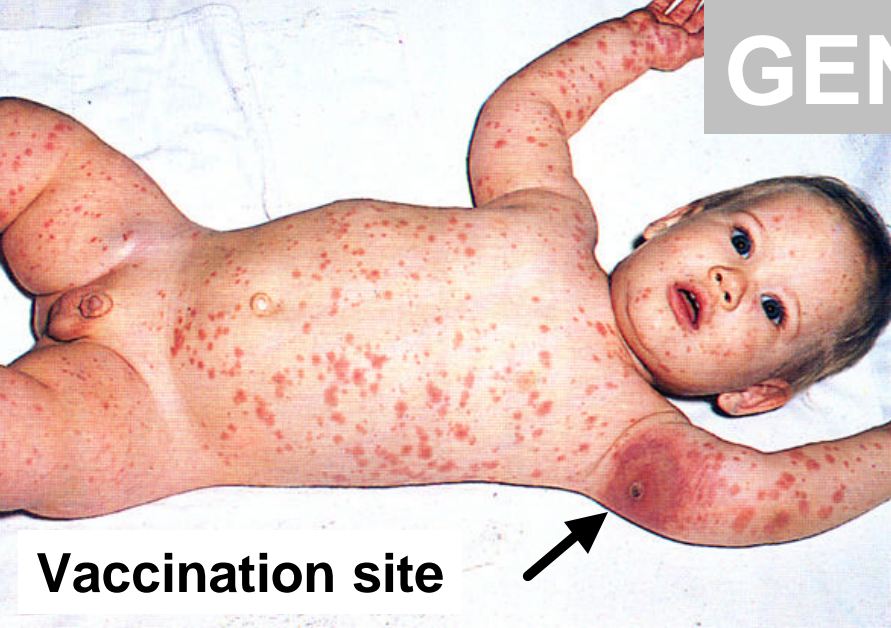

**Sometimes resembles
Smallpox**

Regional form

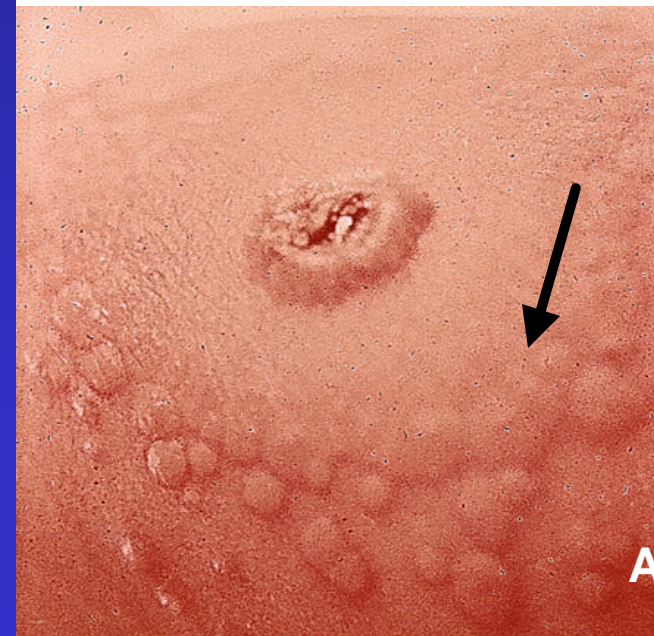

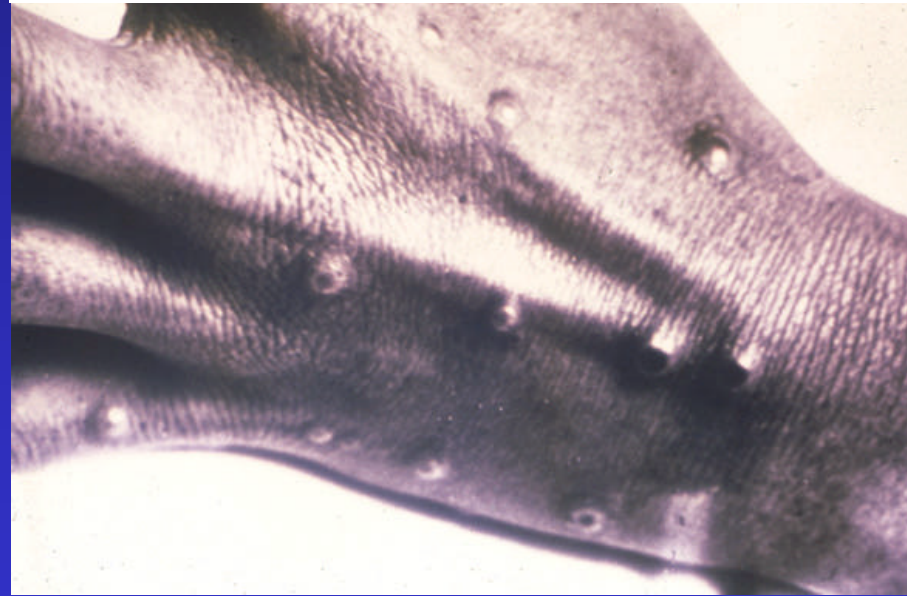

Photo credit: J. Michael Lane, MD MPH
CDC Teaching slide set

Adverse reactions following smallpox vaccination





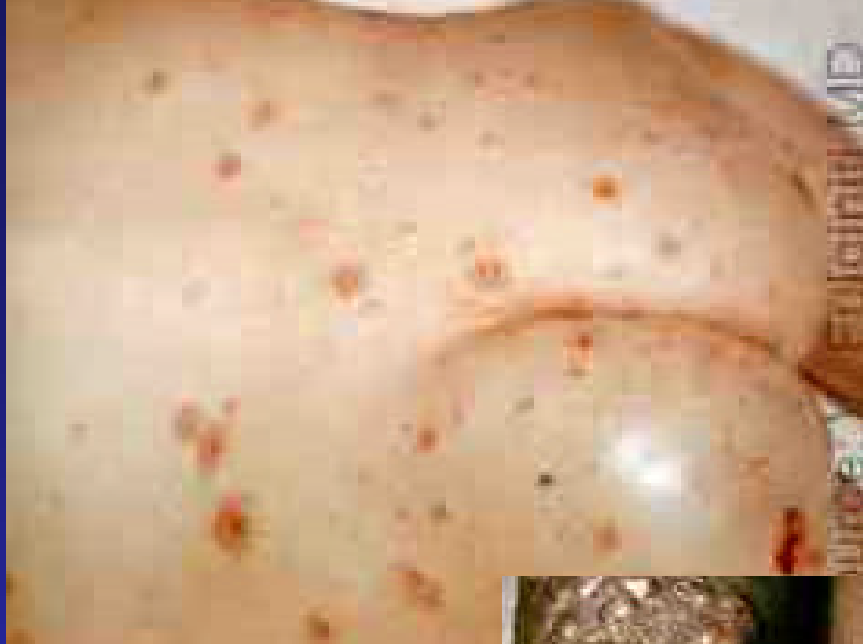

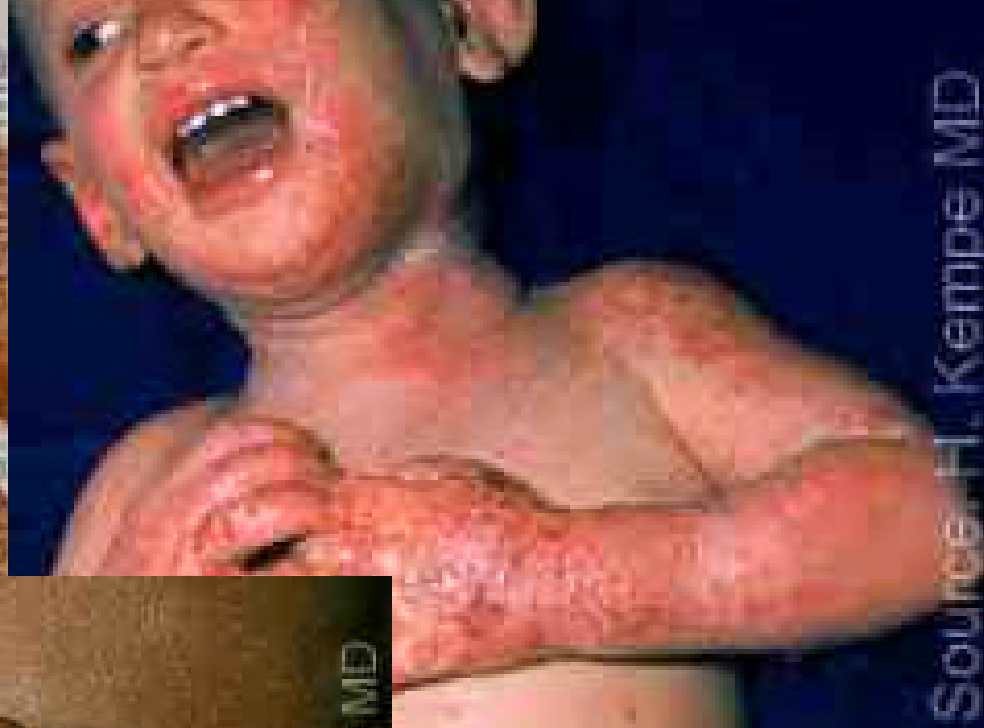

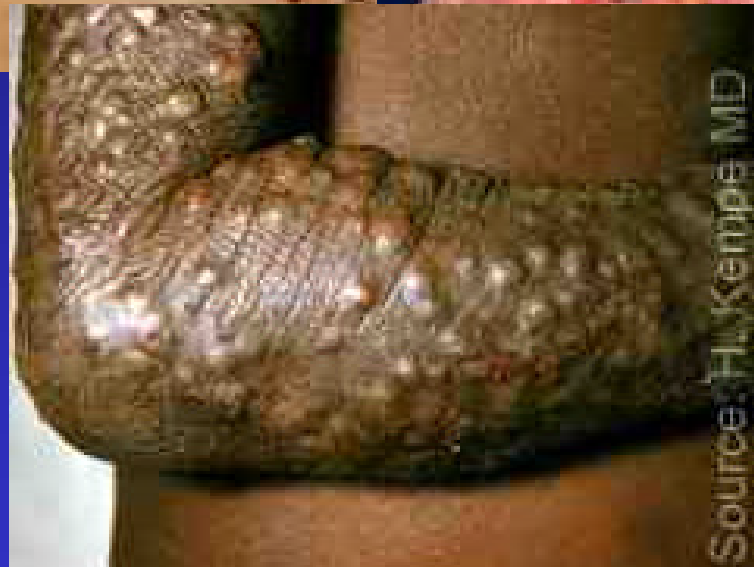

Generalized vaccinia – varying presentation

Photo credit: V. Fulginiti, MD and Logical Images

<http://www.bt.cdc.gov/training/smallpoxvaccine/reactions/default.htm>



Eczema Vaccinatum

- Localized or generalized papular, vesicular or pustular rash
- Onset concurrent or shortly after vaccinia lesion at vaccination site
- Lesions follow same course as vaccination site, may be confluent with/without umbilication
- Fever, lymphadenopathy and systemically ill



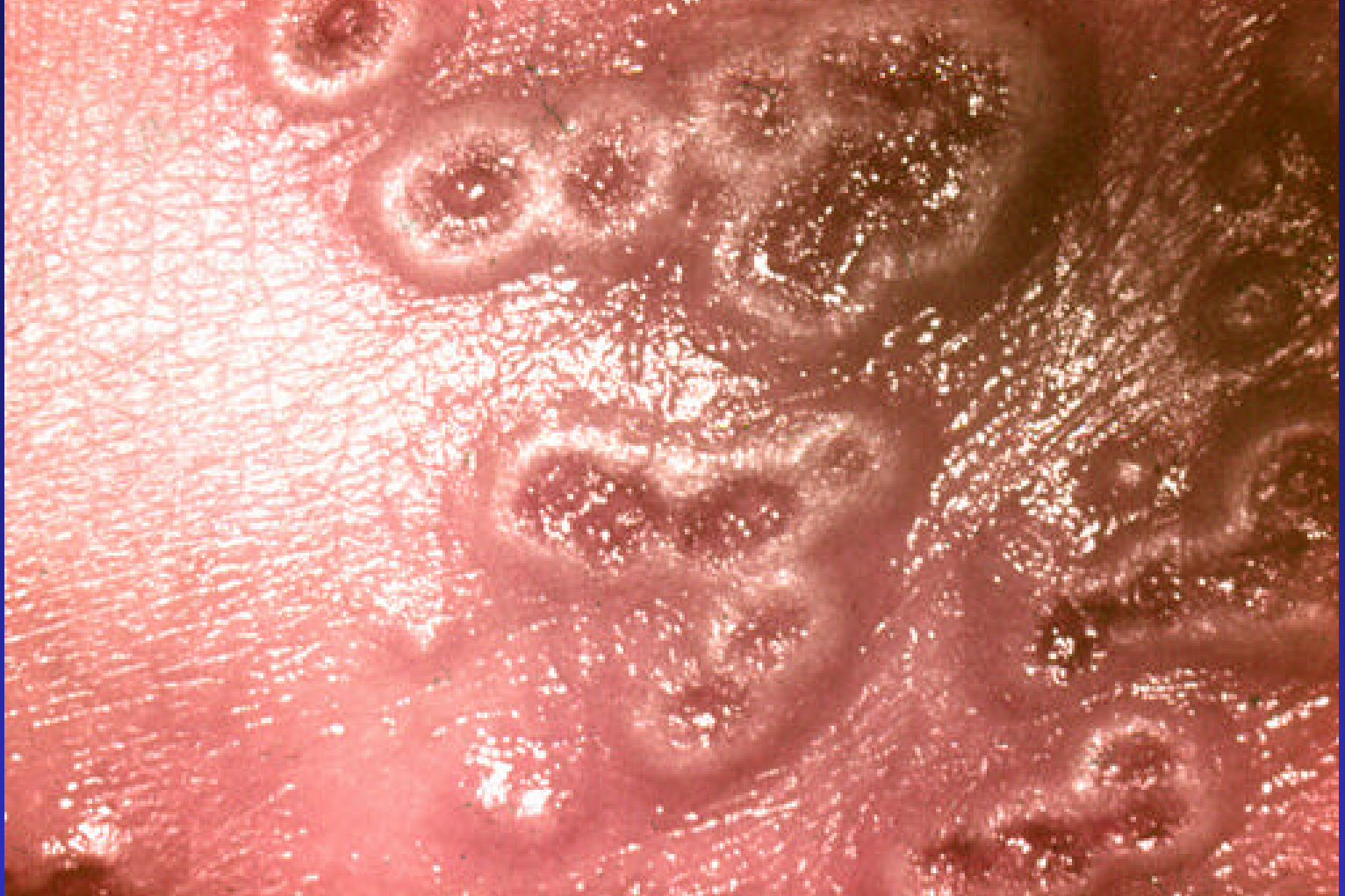

Eczema Vaccinatum in 3yo contact

Lesions resemble normal vaccination site

Photo credit: J. Michael Lane, MD MPH

CDC Teaching slide set

Adverse reactions following smallpox vaccination





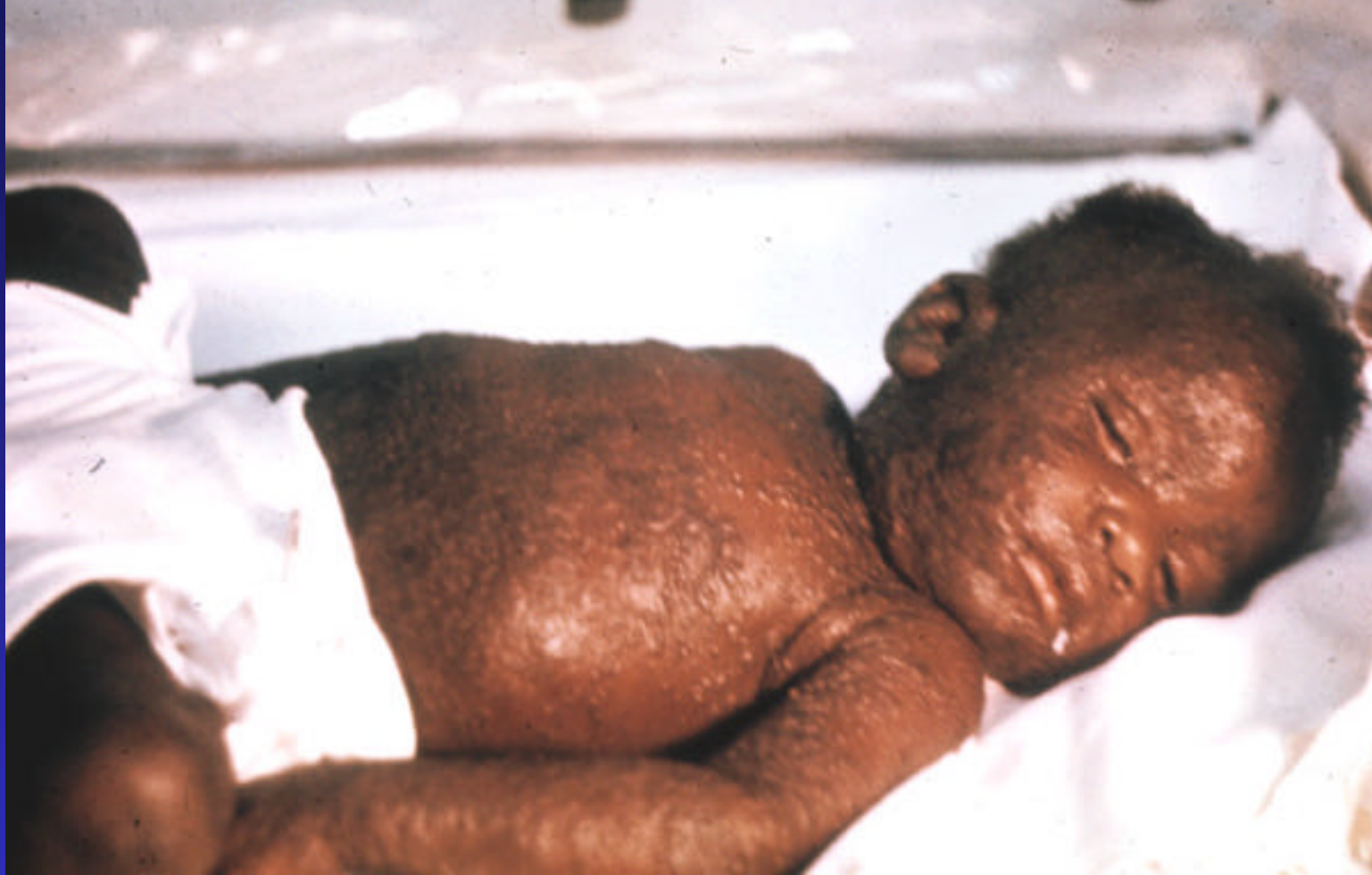

Eczema Vaccinatum in Contact Outcome: death

Photo credit: J. Michael Lane, MD MPH

CDC Teaching slide set

Adverse reactions following smallpox vaccination



Eczema Vaccinatum

- **Predilection for site of atopic dermatitis (eczema) eruptions**
- **Severity independent of the activity of the underlying eczema**
- **In contacts onset ~5-19 days following suspected exposure**
- **Severe cases among contacts of recently vaccinated person**



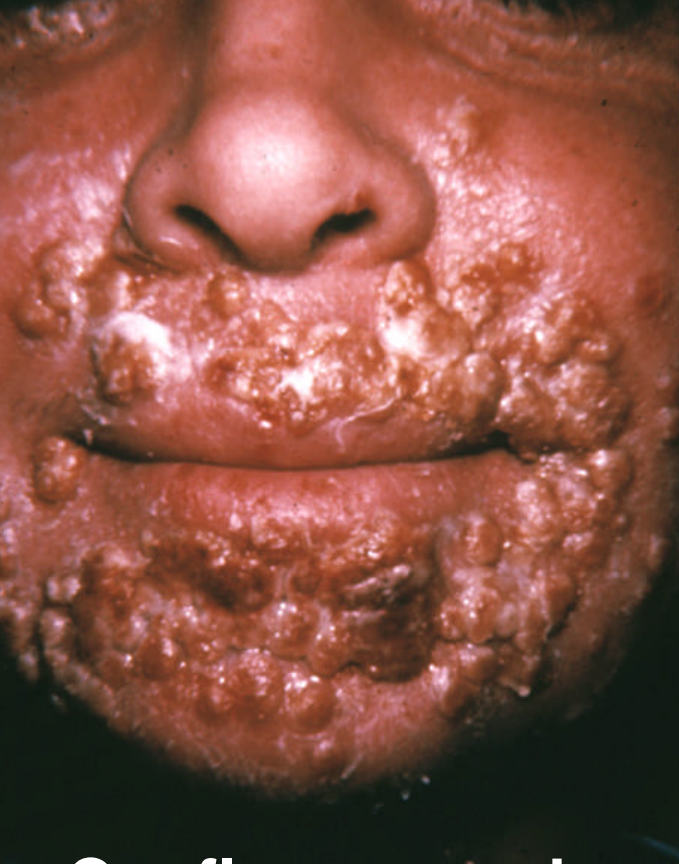

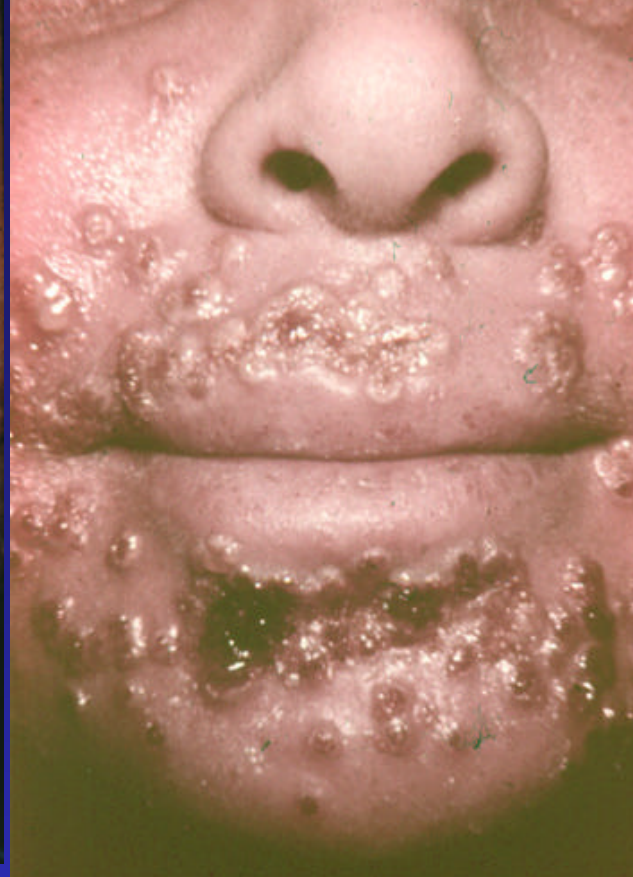

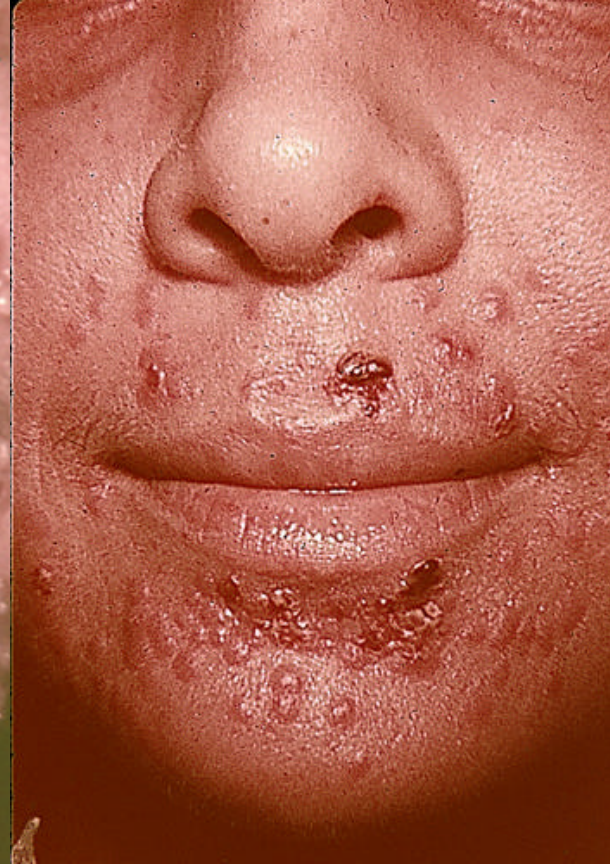

**Confluence and
Umbilication
14 days post-vaccination**

**3 days later
VIG started
Edema, crusting**

**3 days after VIG
14 days post-vaccination
Resolution, pit and s**

Progression of EV in first-time vaccinee treated with VIG

Photo credit: J. Michael Lane, MD MPH



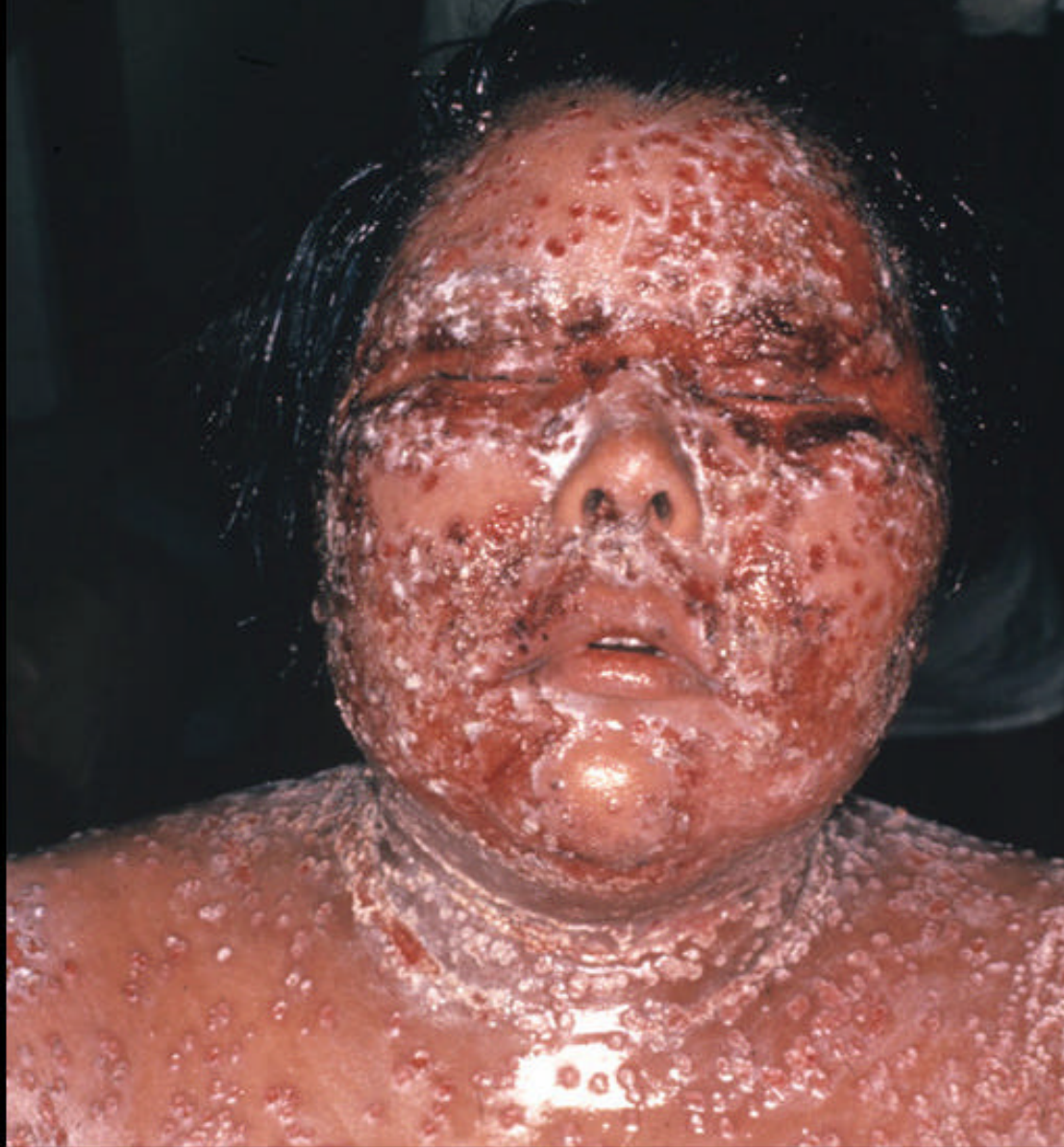

Eczema vaccinatum in a contact

Photo credit: J. Michael Lane, MD MPH
CDC Teaching slide set



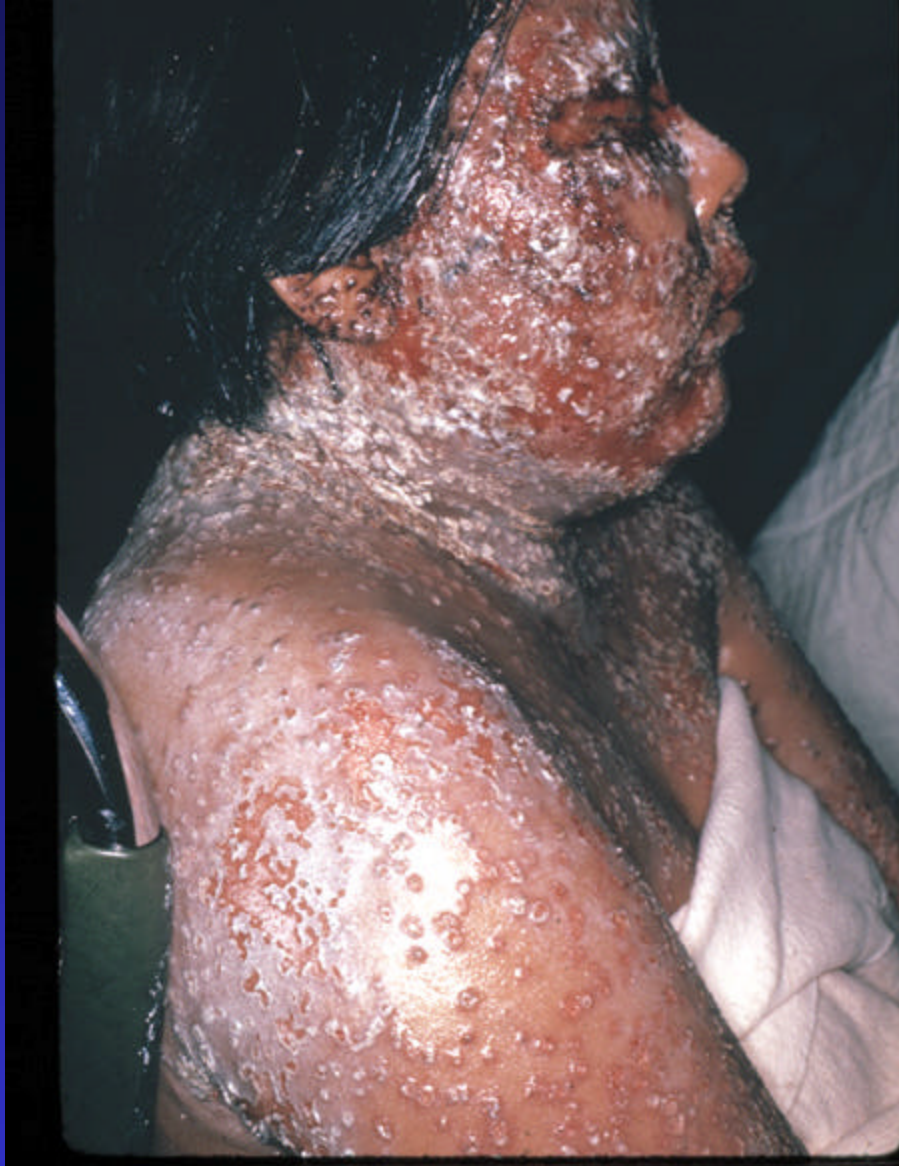

Eczema vaccinatum in a contact

Photo credit: J. Michael Lane, MD MPH
CDC Teaching slide set Adverse reactions



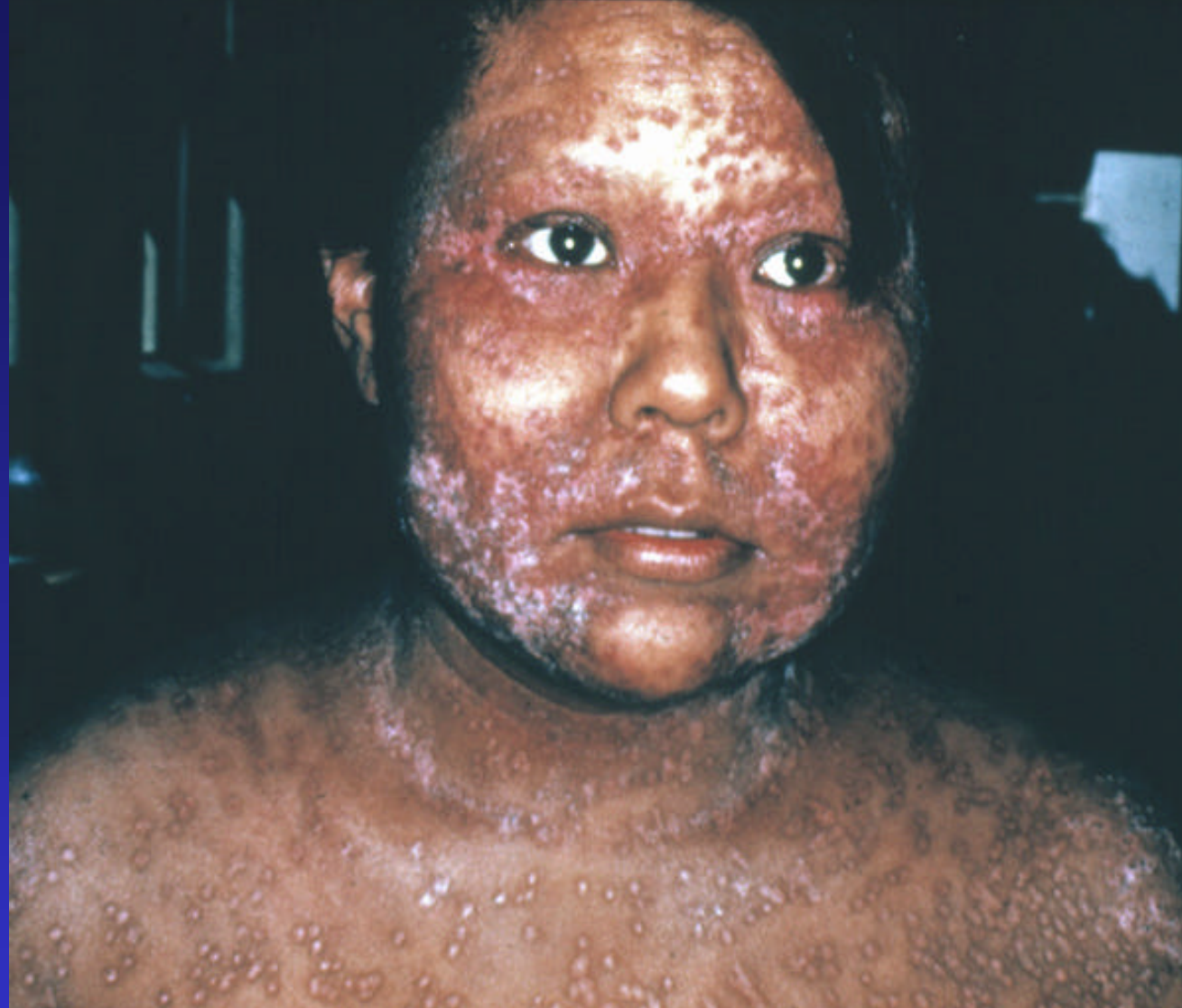

Eczema vaccinatum in a contact with residual scarring

Photo credit: J. Michael Lane, MD MPH
CDC Teaching slide set Adverse reactions



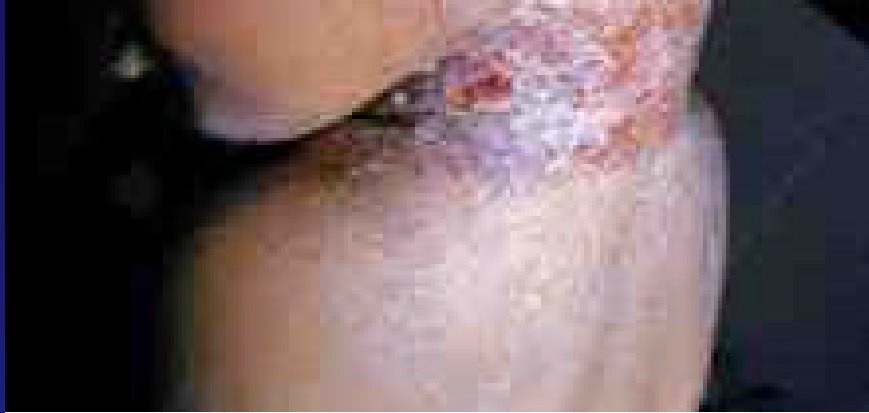

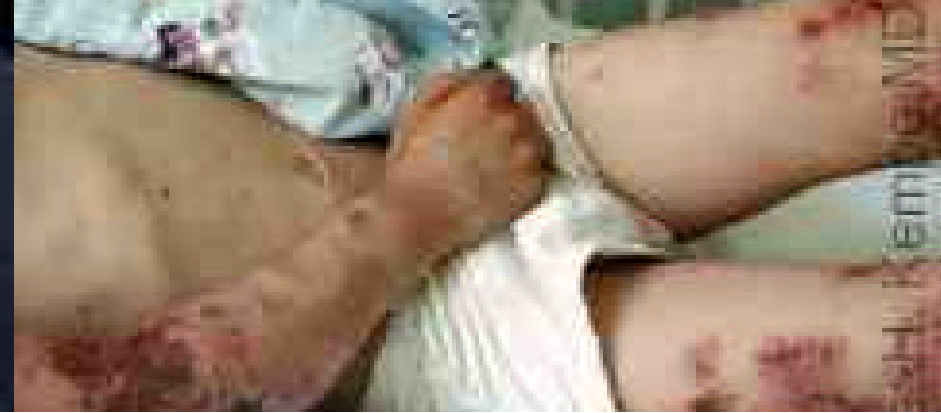

EV predilection for sites of
atopic dermatitis (eczema)



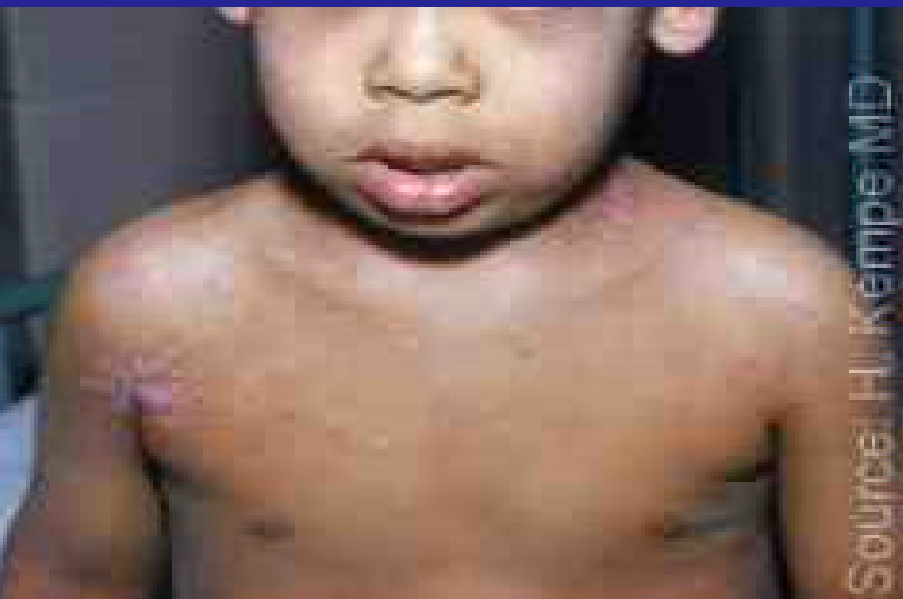

Healed EV



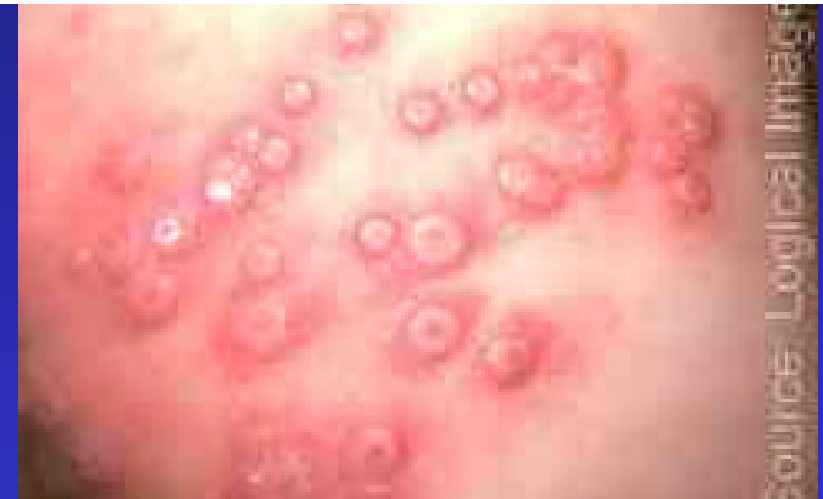

**Multiple umbilicated
EV papular lesions**

Photo credit: V. Fulginiti, MD, H. Kempe MD and Logical Images

<http://www.bt.cdc.gov/training/smallpoxvaccine/reactions/default.htm>



Eczema Vaccinatum

- **Management**
 - Hemodynamic support
 - Meticulous skin care
 - Early treatment with VIG
 - Treatment of secondary bacterial or fungal infections as needed
- **Lesions contain vaccinia virus: infection control precautions**

Progressive Vaccinia

- **Rapid, progressive and painless extension of central vaccination lesion OR progression without apparent healing after 15 days**
- **Virus continues to spread locally and through viremia (metastatic lesions to skin, viscera and bone)**
- **Initially little or no inflammation at the site and generally little pain**
- **Bacterial superinfection may develop later**

Progressive Vaccinia

- Occurs almost exclusively among persons with cellular immunodeficiency
- Can occur in persons with humoral immunodeficiency
- Can occur following revaccination of people who have become immunosuppressed since their primary vaccination

Progressive Vaccinia: Prognosis

- Protective T-cell count level and humoral immunity unknown although anecdotal reports of poorer prognosis with CMI deficits
- Better prognosis if immunosuppression is reversible (e.g. systemic steroid use)



Severe take



Severe Take



Atypical PV in 64yo with lymphoma and
IgA, IgM and IgA deficiency

Photo credit: J. Michael Lane, MD MPH
CDC Teaching slide set Adverse reactions

Progressive Vaccinia vs. Severe Take

- Distinguishing features of severe take:
 - Resolves in 1-2 weeks w/o therapy
 - Has signs and symptoms of inflammatory response
 - Pain is present
 - Lesion does not rapidly extend
 - Absence of metastatic lesions
 - Occurs in immunocompetent host

PV: Differential Diagnosis

- **Ulcerative take**
- **Severe bacterial infection**
- **Severe chickenpox**
- **Disseminated herpes simplex**
- **Other necrotic conditions**



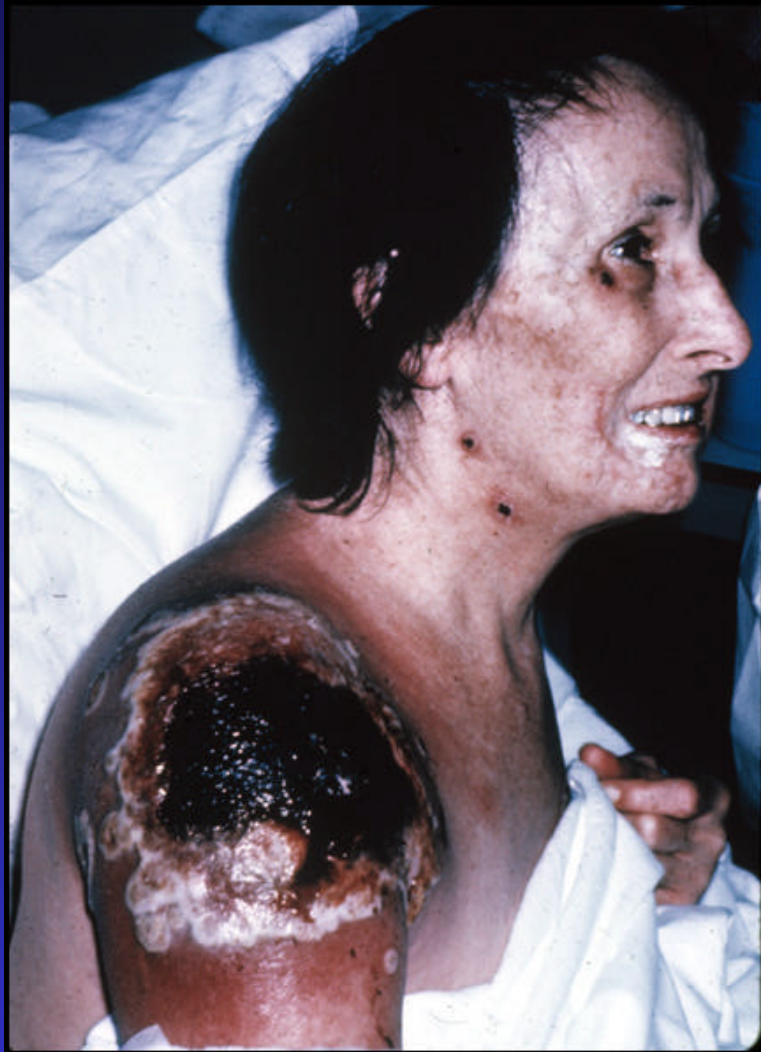

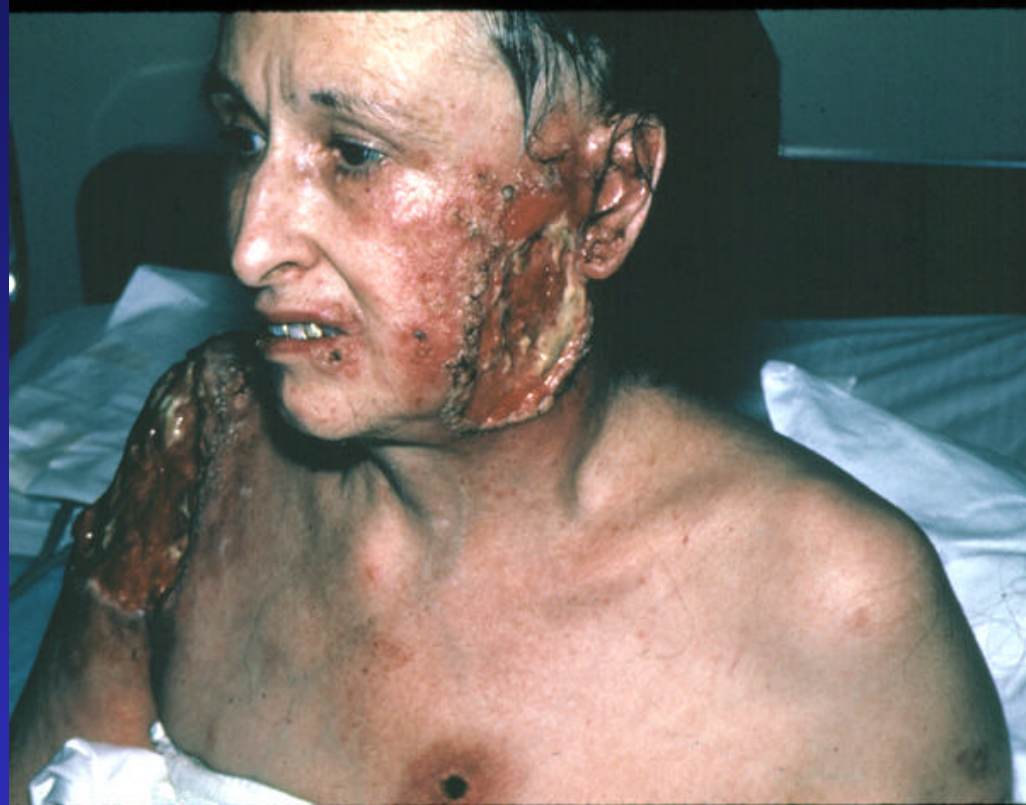

Progressive vaccinia with metastatic lesions in adult with CLL

Photo credit: J. Michael Lane, MD MPH
CDC Teaching slide set Adverse reactions



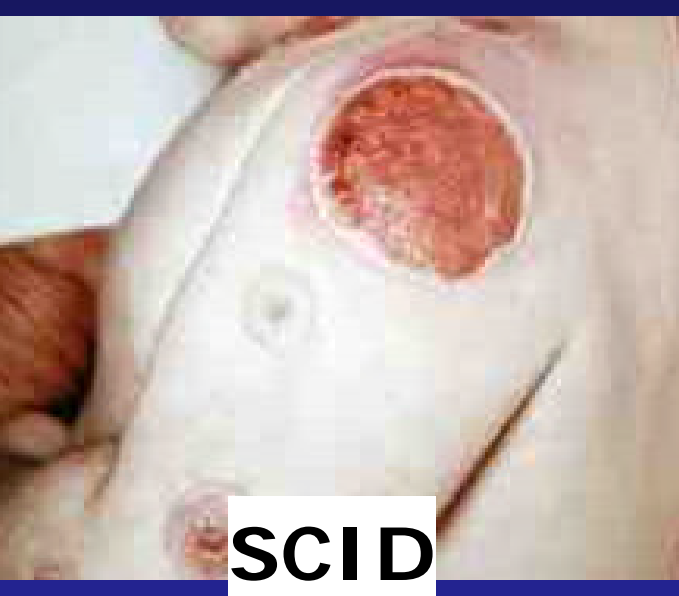

SCID



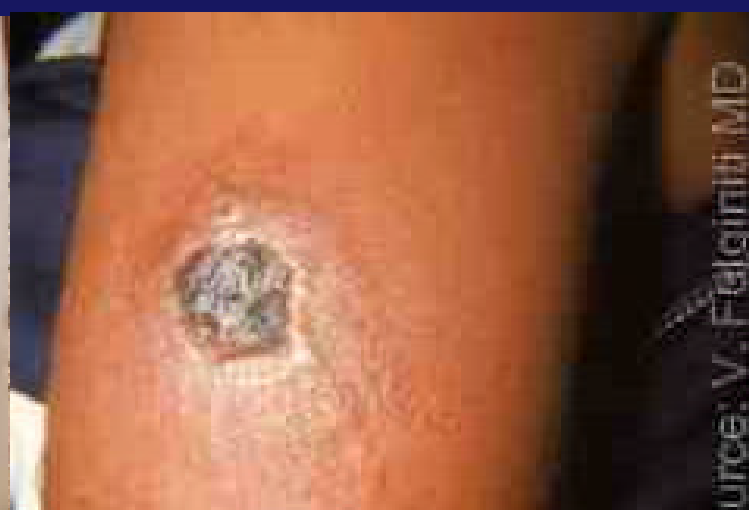

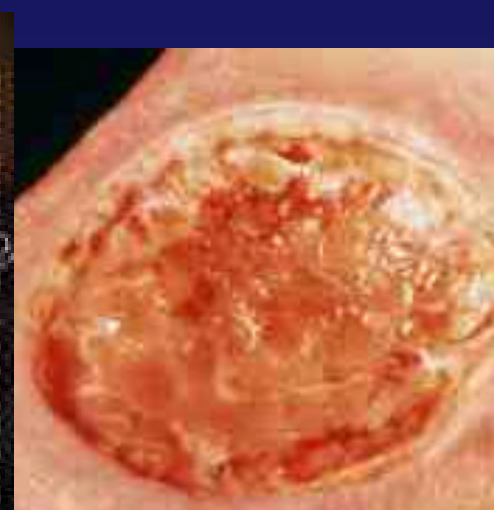

Lymphoma and PV



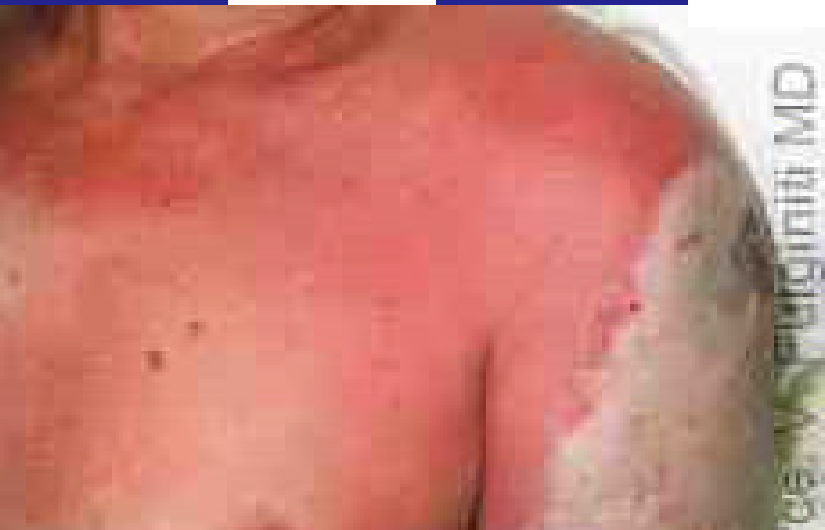

Lymphosarcoma



Hypogammaglobulinemia

Progressive vaccinia





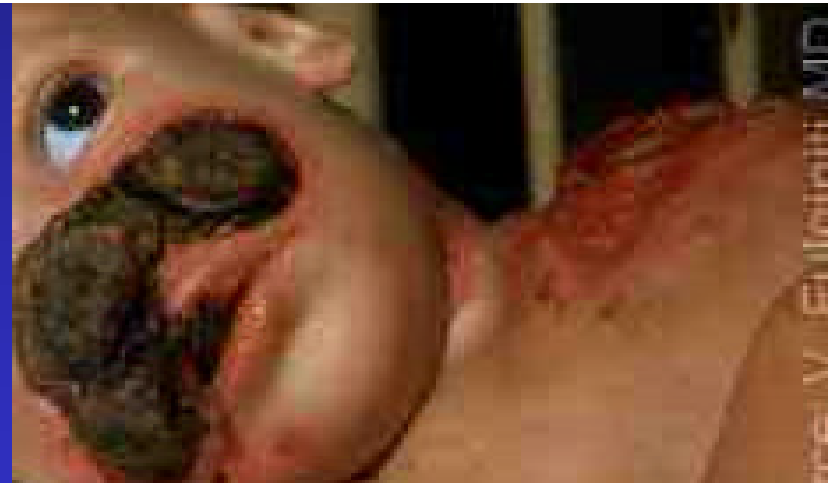

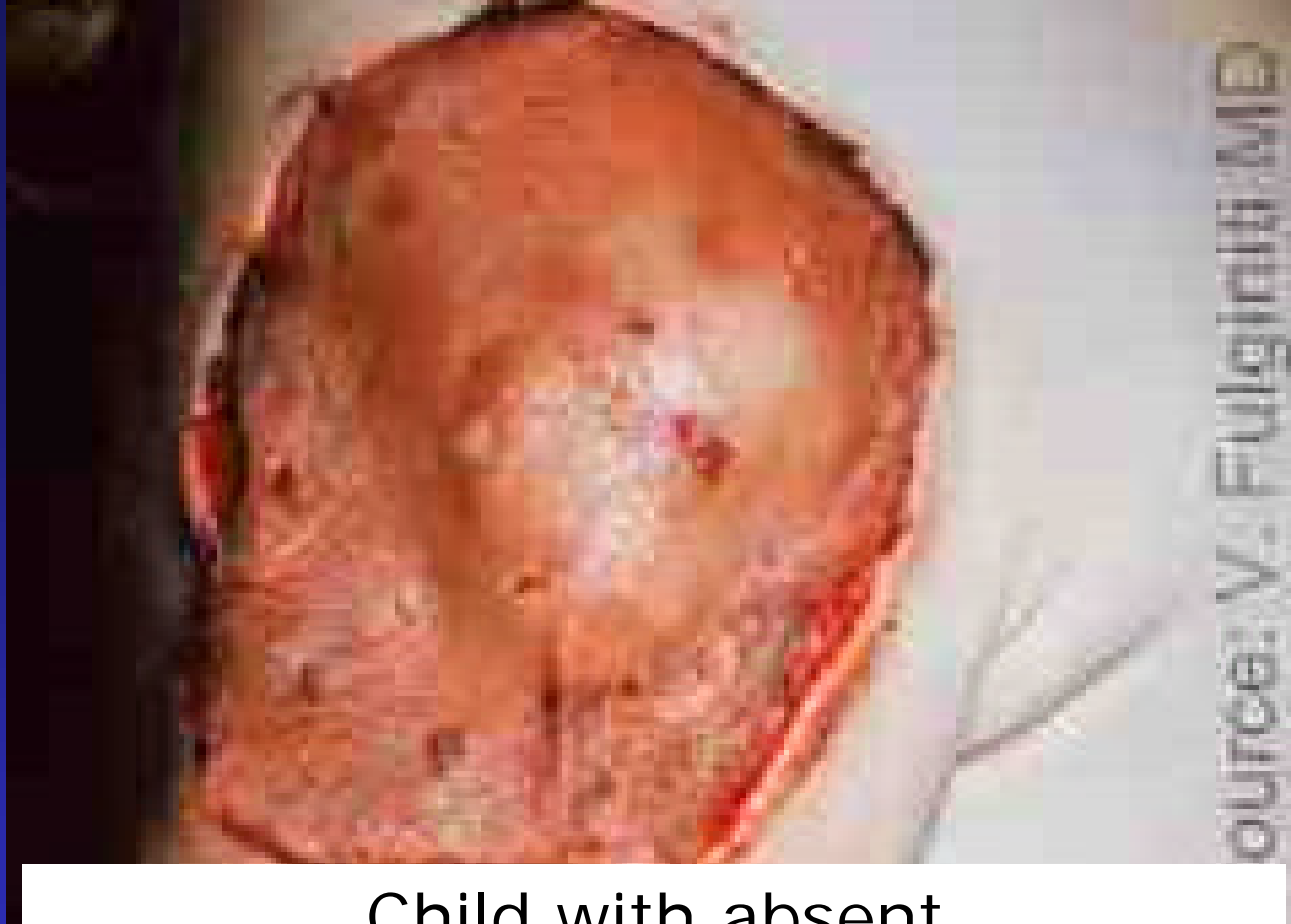

Child with absent
cell-mediated immune function

Progressive vaccinia

Photo credit: V. Fulginiti, MD and Logical Images

<http://www.bt.cdc.gov/training/smallpoxvaccine/reactions/default.htm>





Progressive Vaccinia

- Requires aggressive therapy with VIG
- Newer antivirals not studied in humans. Cidofovir second-line agent
- Surgical debridement used in past with variable success
- Anticipate high mortality rate despite modern advances in medical care
- Lesions contain vaccinia virus: Infection control precautions

Central Nervous System Disease post-vaccination

- Usually affects primary vaccinees <12 months of age and adolescents and adults receiving a primary vaccination
- Presents with any of a variety of CNS signs (e.g., ataxia, confusion, paralysis, seizures, or coma)
- 15%-25% die, 25% develop neurological sequelae

post-vaccinial encephalomyelitis (PVEM)

- PVE - <2 years of age
 - 6-10 days post-vaccination
 - Cerebral vascular changes
- PVEM - >2 years of age
 - 11-15 days post-vaccination
 - Demyelinating changes

PVEM and PVE:

Diagnosis and evaluation

- **Diagnosis of exclusion**
- **Other infectious or toxic causes of encephalitis should be ruled out**
- **Pathophysiology not well understood but thought to be immune response**
- **CSF findings normal or nonspecific**
- **Use of modern imaging studies has not been evaluated**

PVE and PVEM: Treatment

- Treatment is supportive
- VIG not effective
- Anticonvulsive therapy and intensive care may be required

Fetal Vaccinia

- Disseminated viremia with characteristic lesions
- Rare complication (<50 cases reported)
- Cases reported in association with all trimesters, but greatest risk appears to be 3rd trimester
- Outcomes: premature birth, fetal loss, high mortality
- No known pattern of congenital malformations



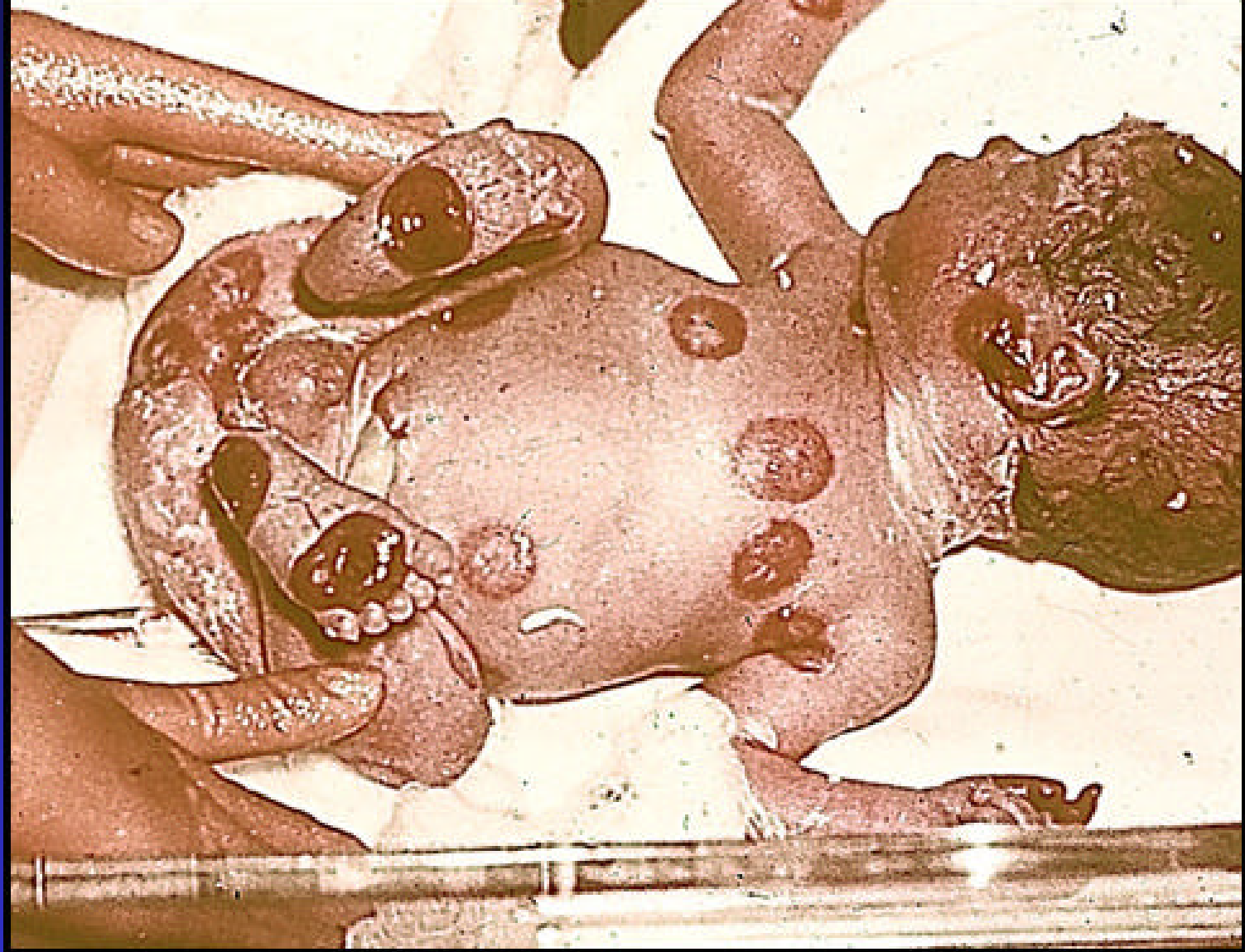

FETAL VACCINIA

Photo credit: J. Michael Lane, MD MPH
CDC Teaching slide set Adverse reactions

Fetal Vaccinia

- **Death usually occurs before birth or in perinatal period**
- **Route of transmission unknown**
- **VIG may be considered if infant born alive with lesions**
- **Antivirals not recommended**
- **No known reliable intrauterine diagnostic test**



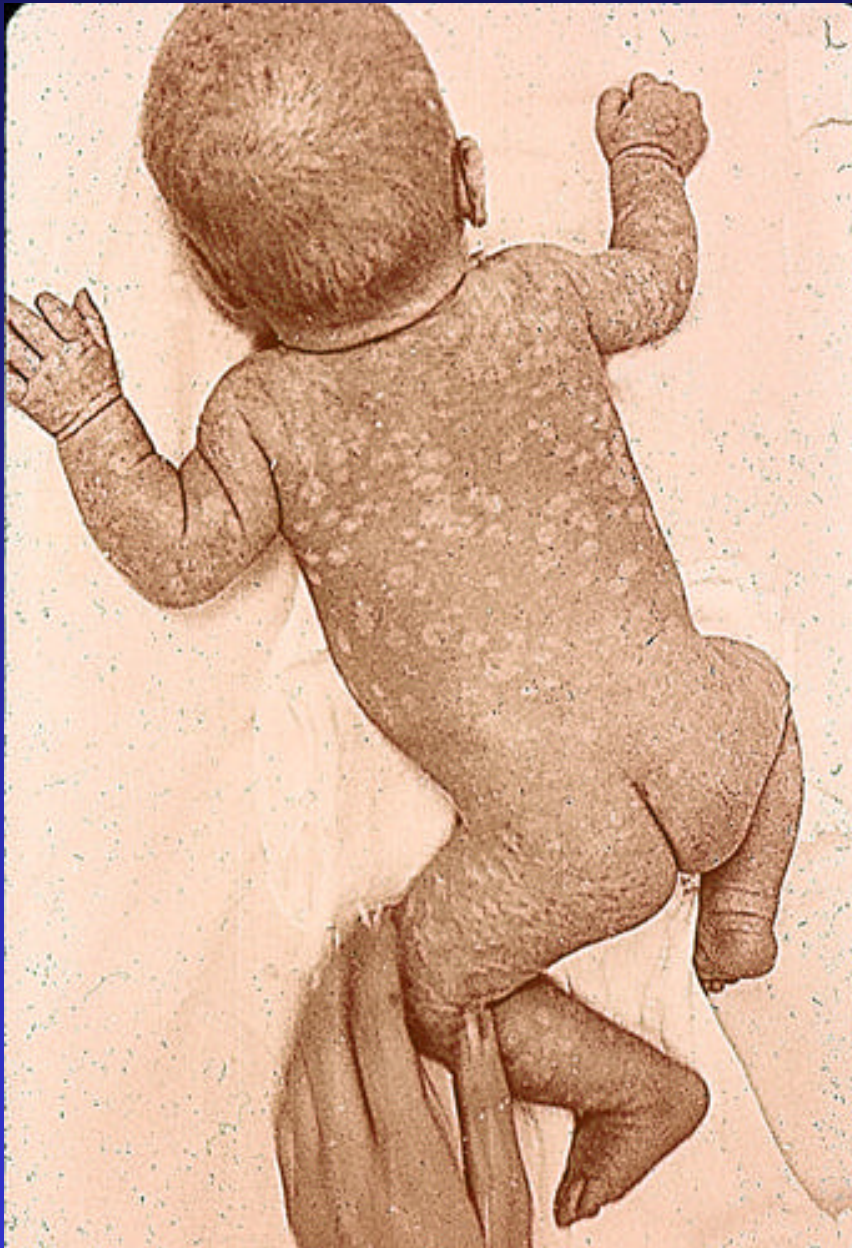

Fetal vaccinia

Photo credit: J. Michael Lane, MD MPH
CDC Teaching slide set Adverse reactions
following smallpox vaccination

Other reported adverse reactions

- Cardiac: pericarditis, myocarditis
- Neurological: TM, seizures, paralysis
- Osteomyelitis (virus recovered)
- Skin changes at the vaccination scar: Malignancy, discoid lupus and Graves myxedema
- Erythema nodosum leprosum or neuritis in leprosy patients

For More Information

- **CDC Smallpox website**
www.cdc.gov/smallpox
- **National Immunization Program website**
www.cdc.gov/nip
- **Clinical Evaluation Tools**
www.bt.cdc.gov/agent/smallpox/vaccination/clineval
- **CDC Clinician Information Line**
1-877-554-4625

Certain images supplied by:

Dr. J. Michael Lane

Dr. Vincent Fulginiti

Dr. Henry Kempe

Dr. John Leedom

NEJM

National Institutes of Health

Logical Images, Inc.